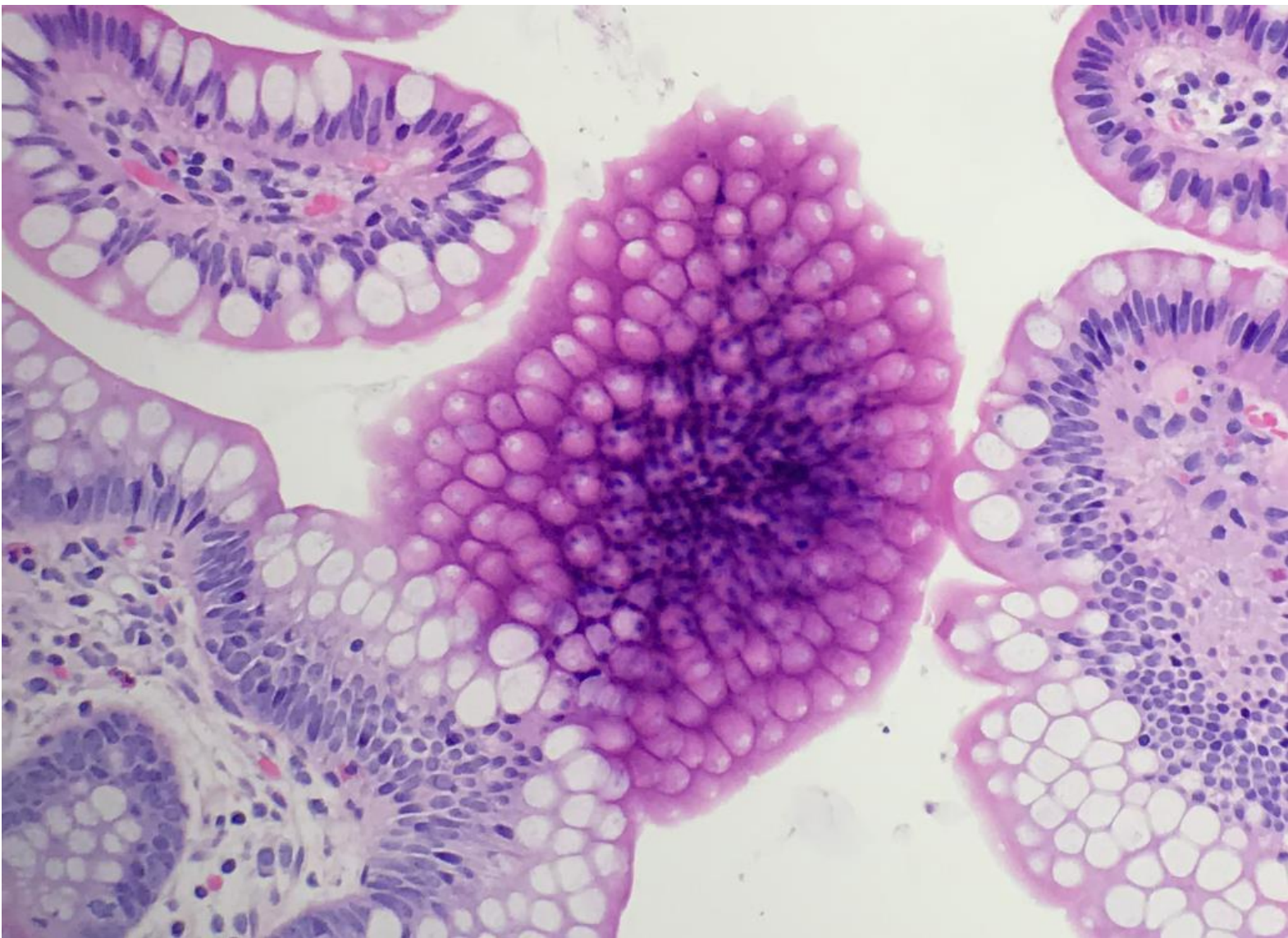




South Bay
Pathology
Society
October 2026

26-1001

Shirley Chan Sanchez, Anjanaa Vijayanarayanan; UCSF

78W with CLL/SLL diagnosed in 2001 and subsequently treated for refractory disease. Most recent bone marrow involved by CD5-positive low-grade B-cell lymphoma consistent with CLL/SLL, with deletion of ATM (11q22). She recently developed a new supraclavicular lymphadenopathy.

Lymph Node (needle core biopsy)





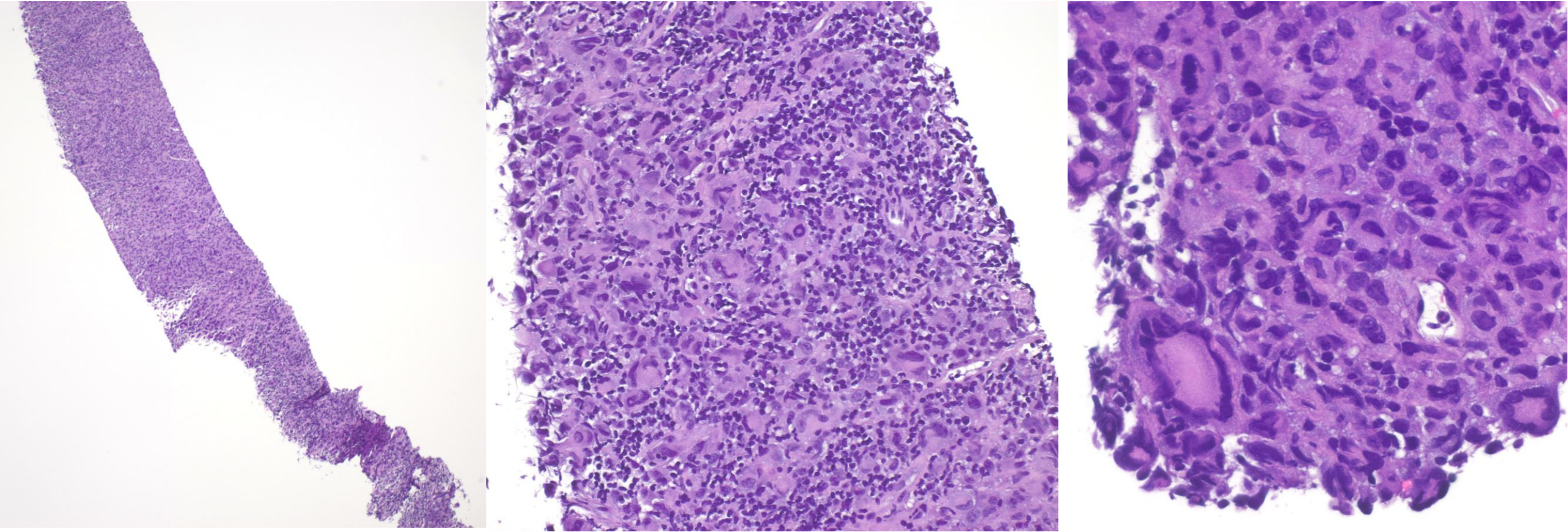

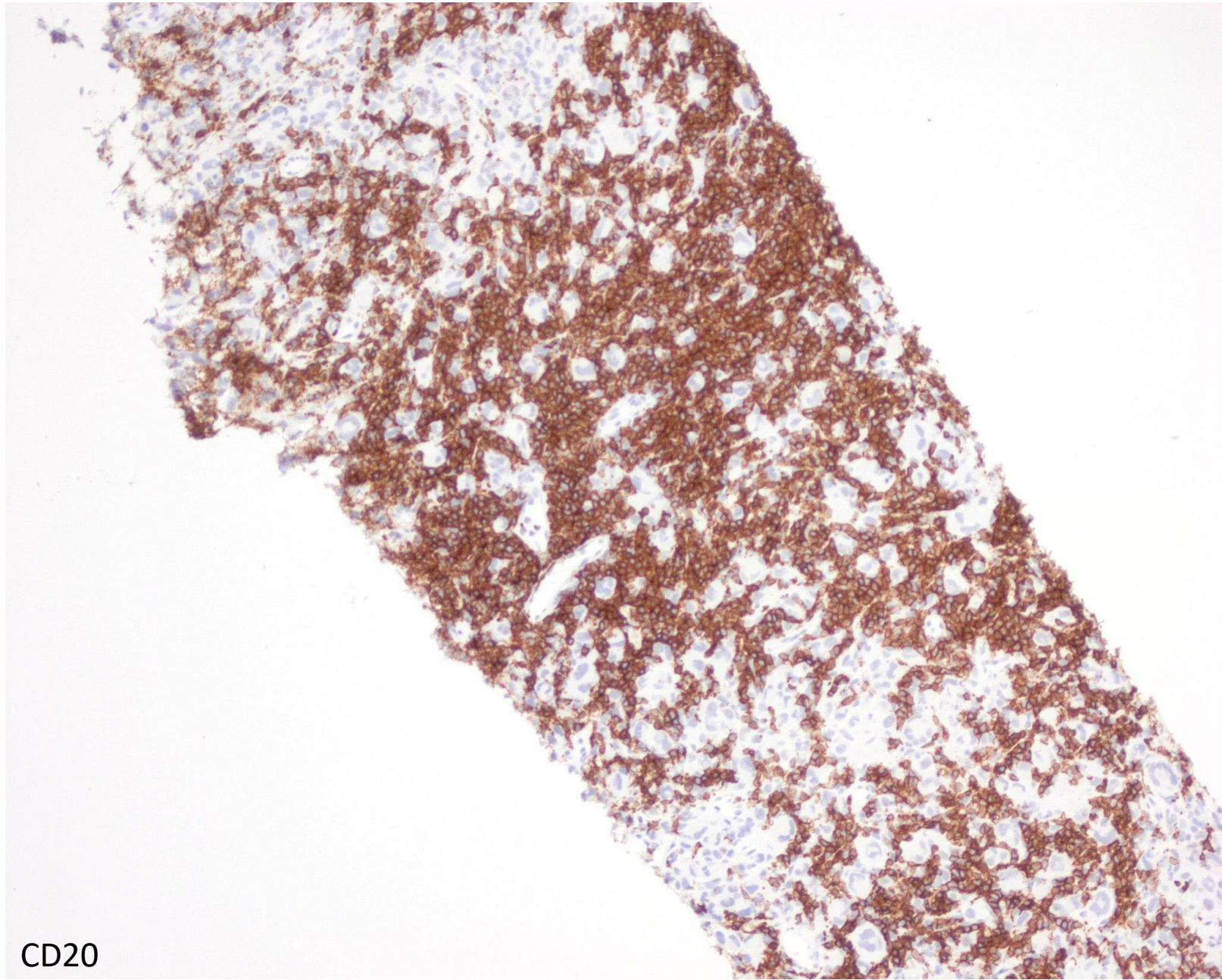

CD20

DIAGNOSIS?



26-1002

Shirley Chan Sanchez, Anjanaa Vijayanarayanan; UCSF

67 year-old-male with PMH of Lupus, presenting for thrombocytopenia, leukopenia and macrocytic anemia. Past skin biopsy was consistent with histiocytoid variant of Sweet's syndrome. WBC: 2.5 (low)

RBC: 3.57 (low) Hemoglobin: 12.6 (low) Platelet: 85 (low).

- Serum Protein Electrophoresis (SPEP)

- IgG: 1,167
- IgA: 713 (high)
- IgM: 87

Bone Marrow Aspirate







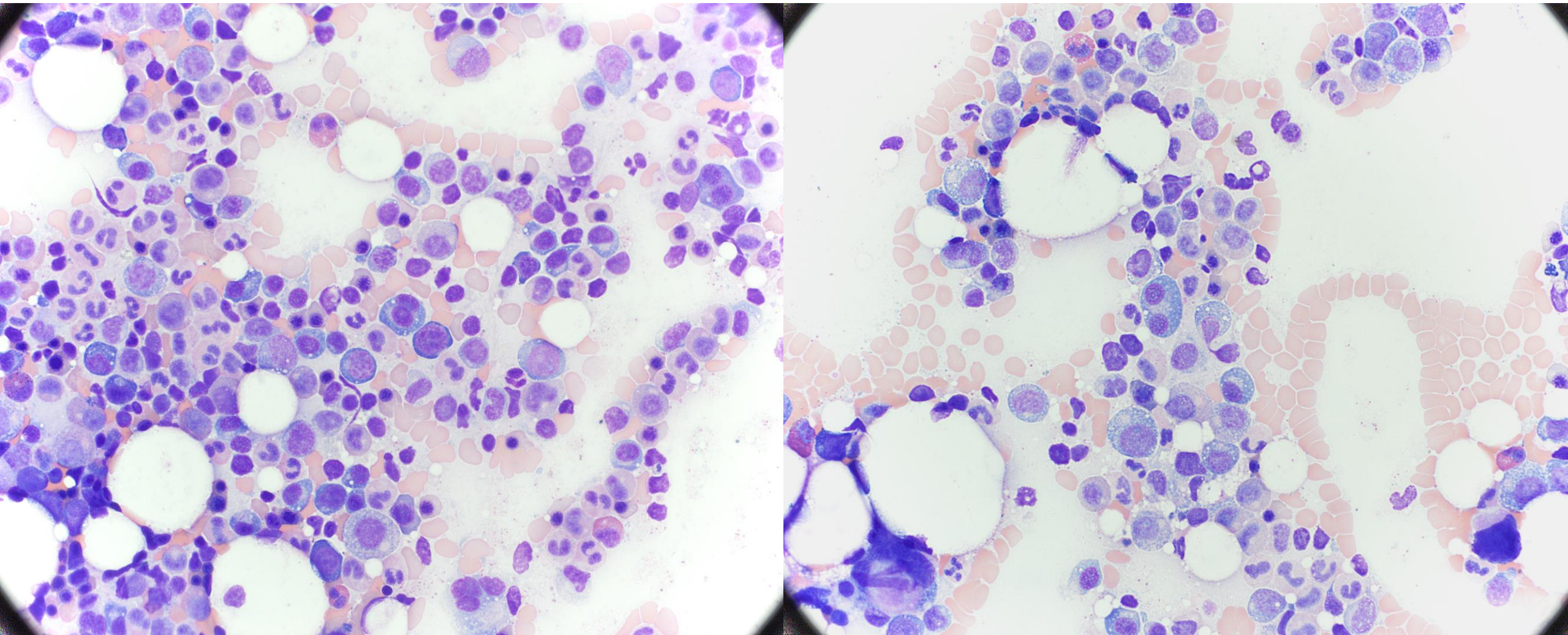

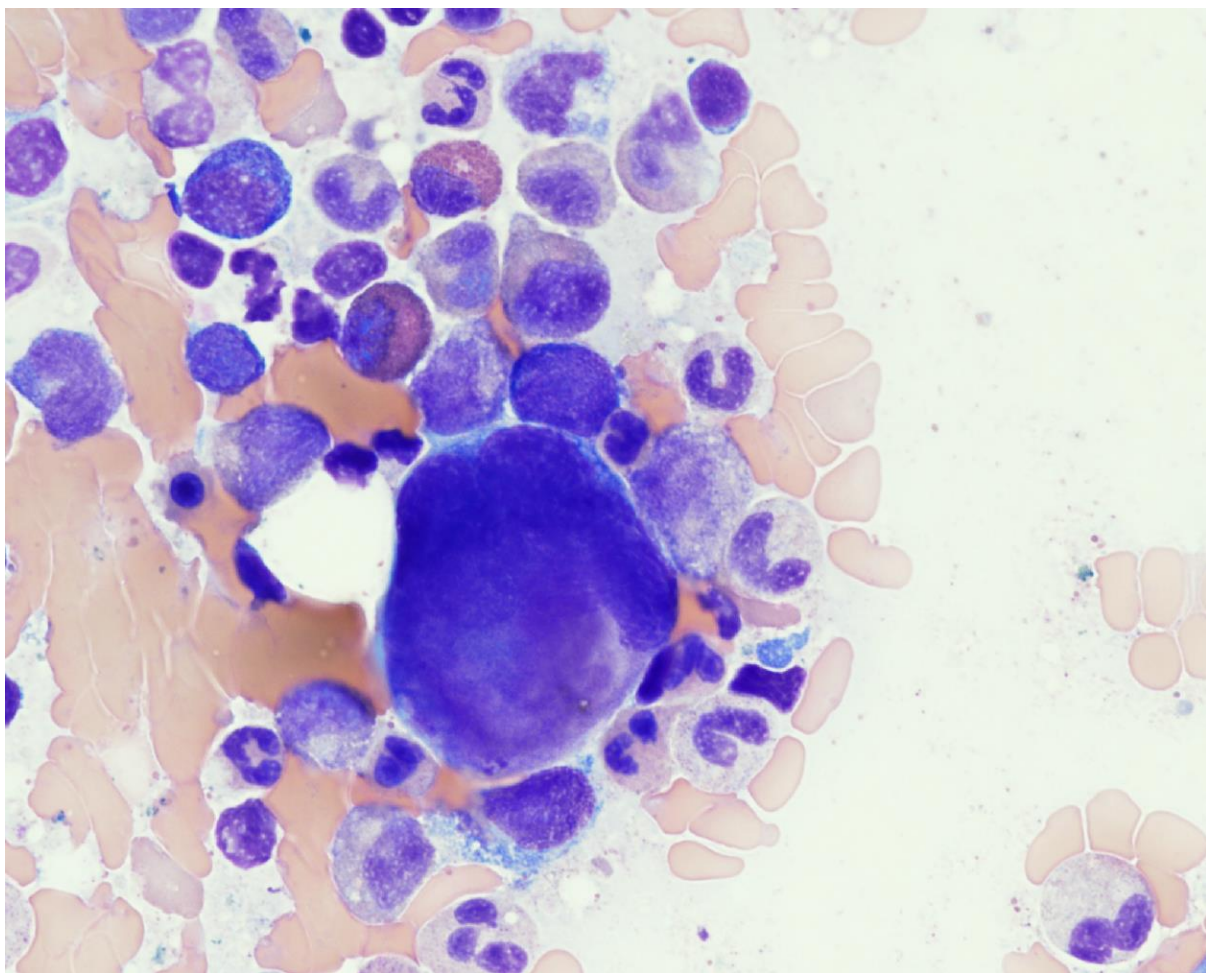

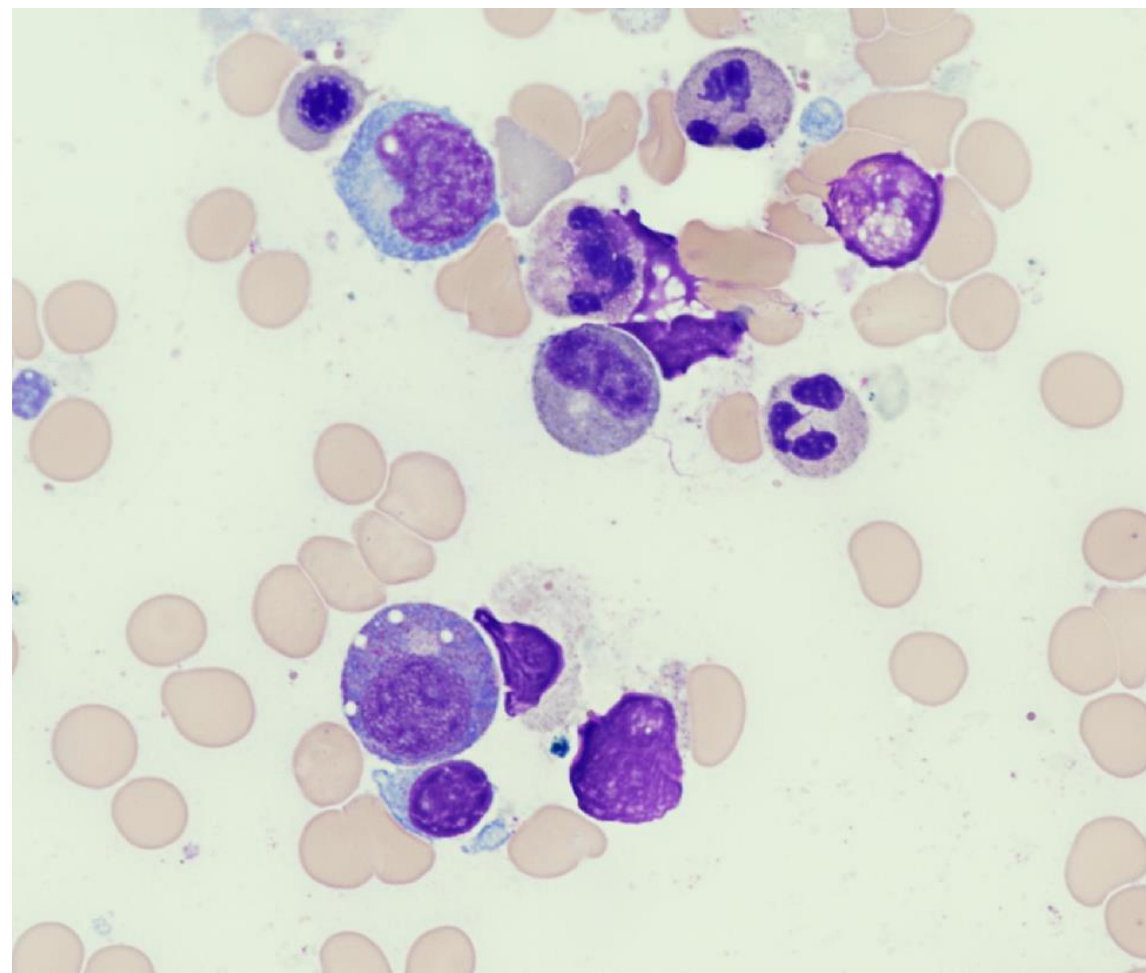

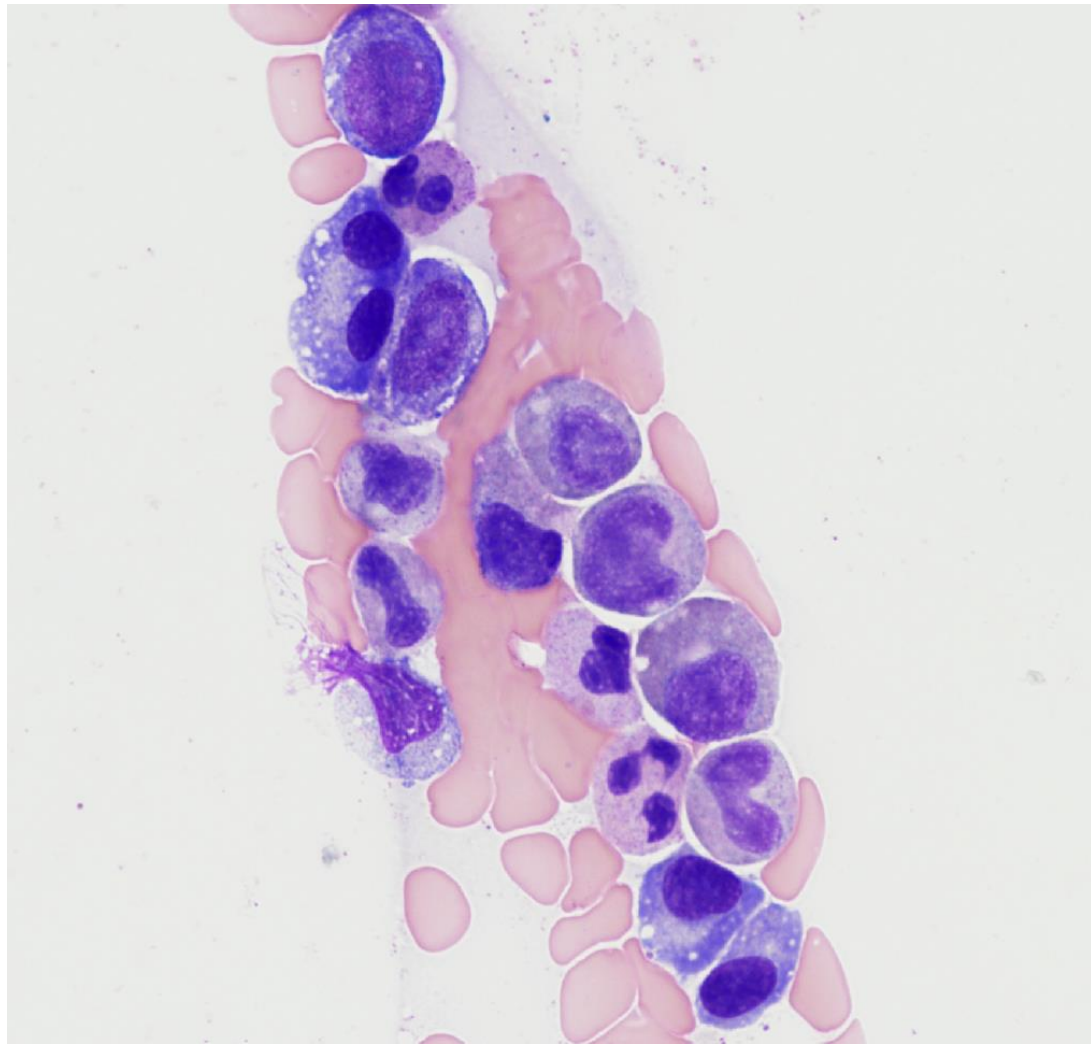

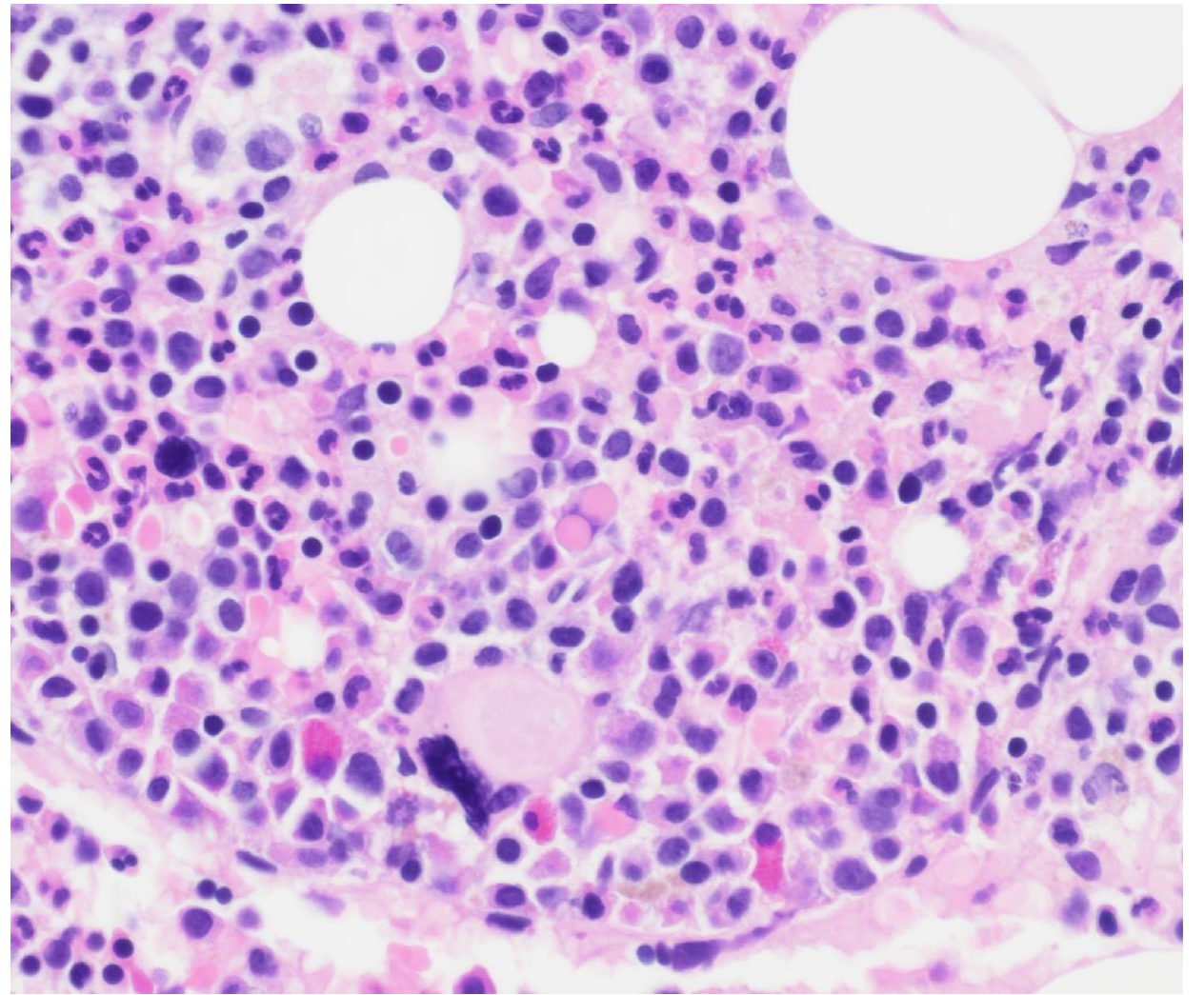

DIAGNOSIS?

26-1003

Jennifer Nguyen, Emily Chan; Stanford

65-year-old man who underwent right nephrectomy for renal mass several years prior, now undergoes biopsy of right retroperitoneal mass

Original kidney biopsy



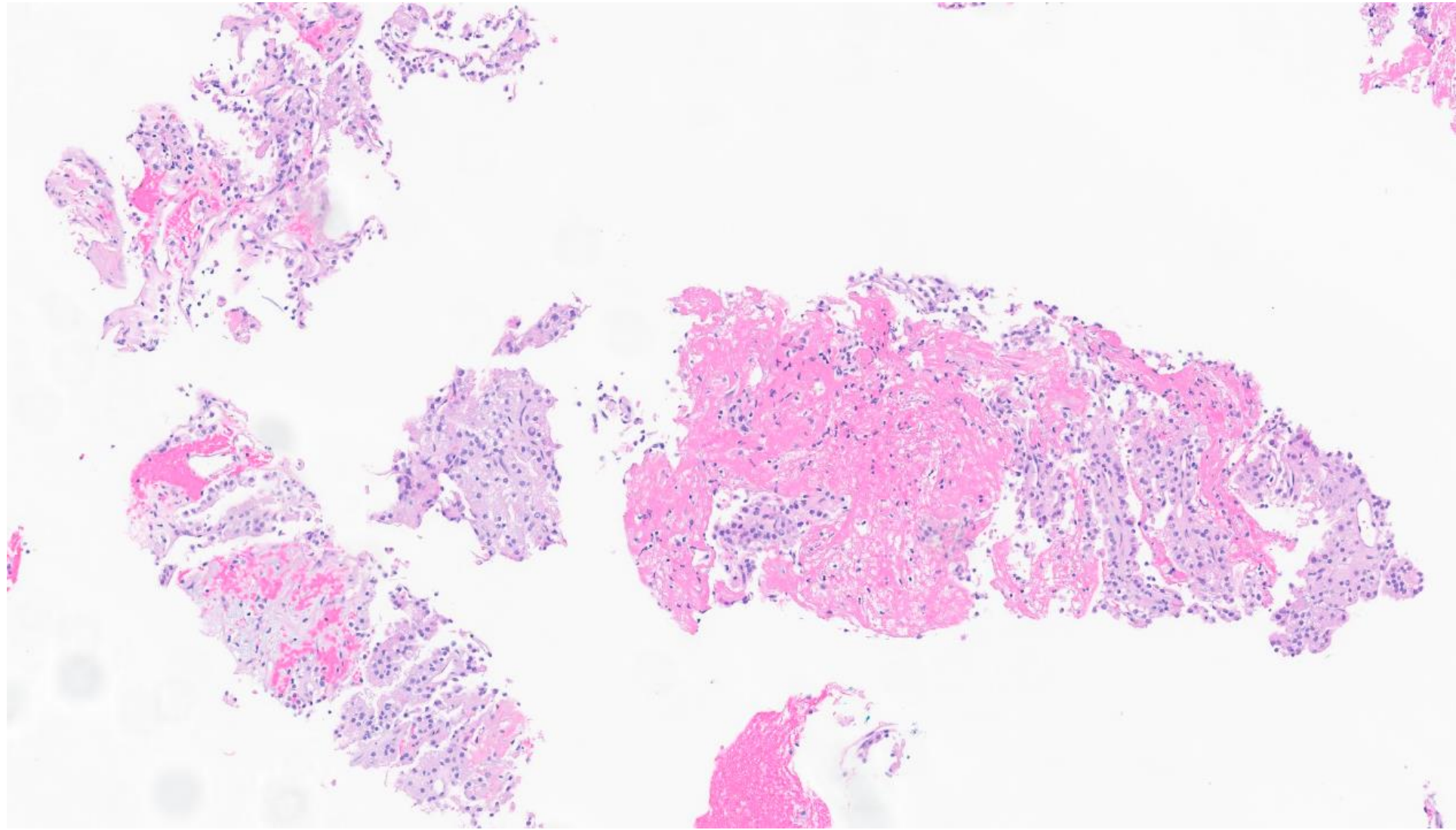

Original kidney biopsy

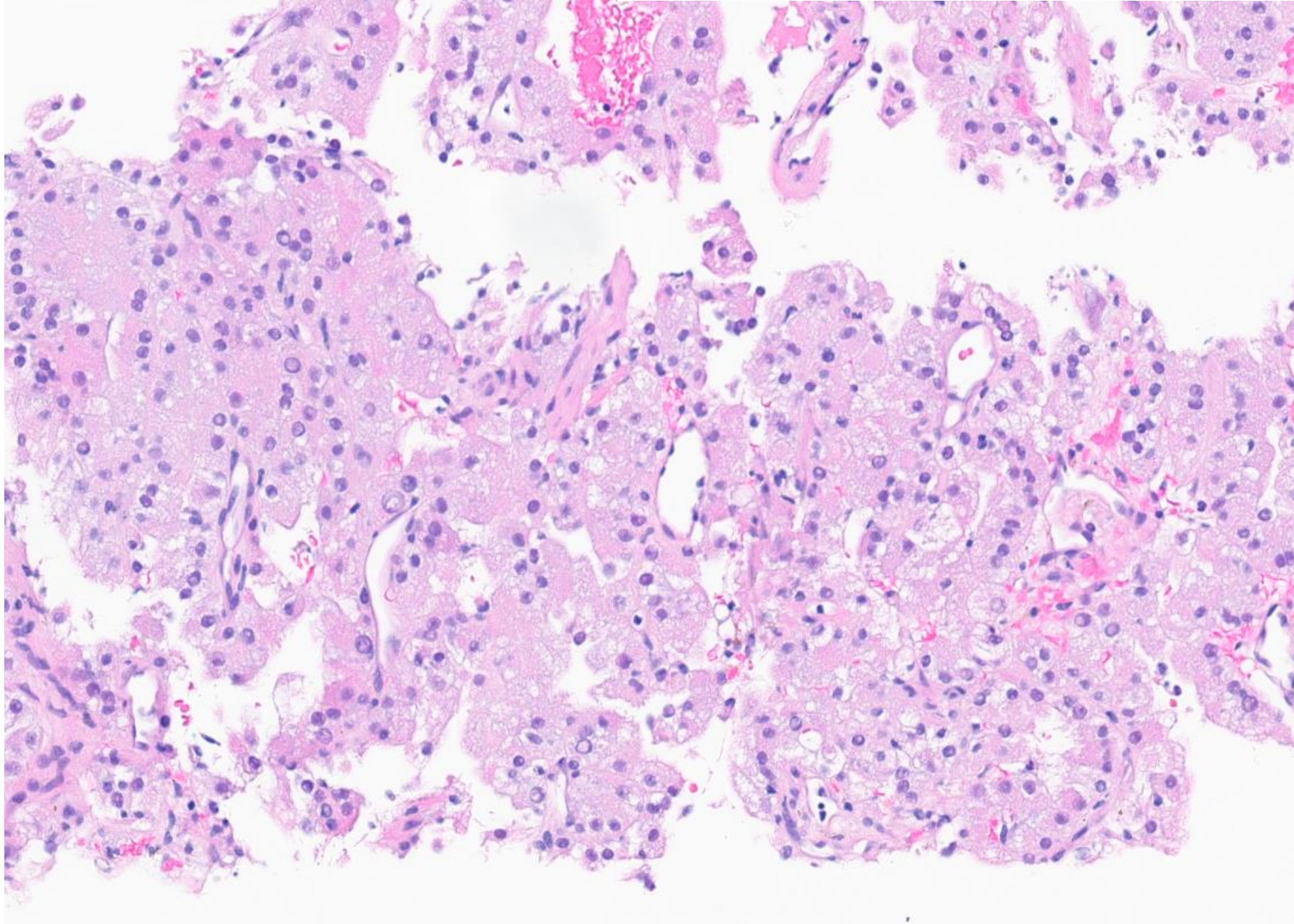

Original kidney biopsy

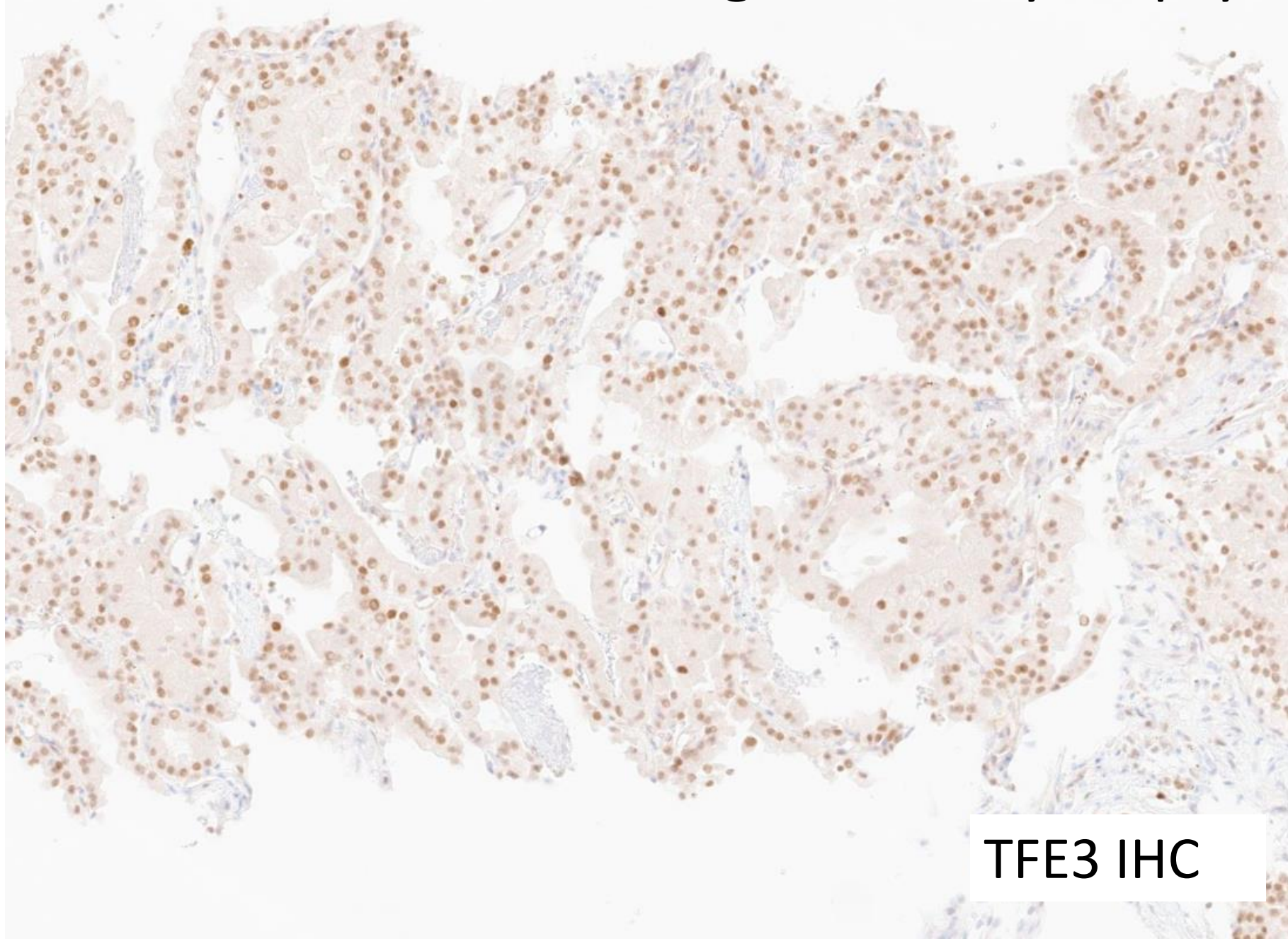

TFE3 IHC

Original kidney resection



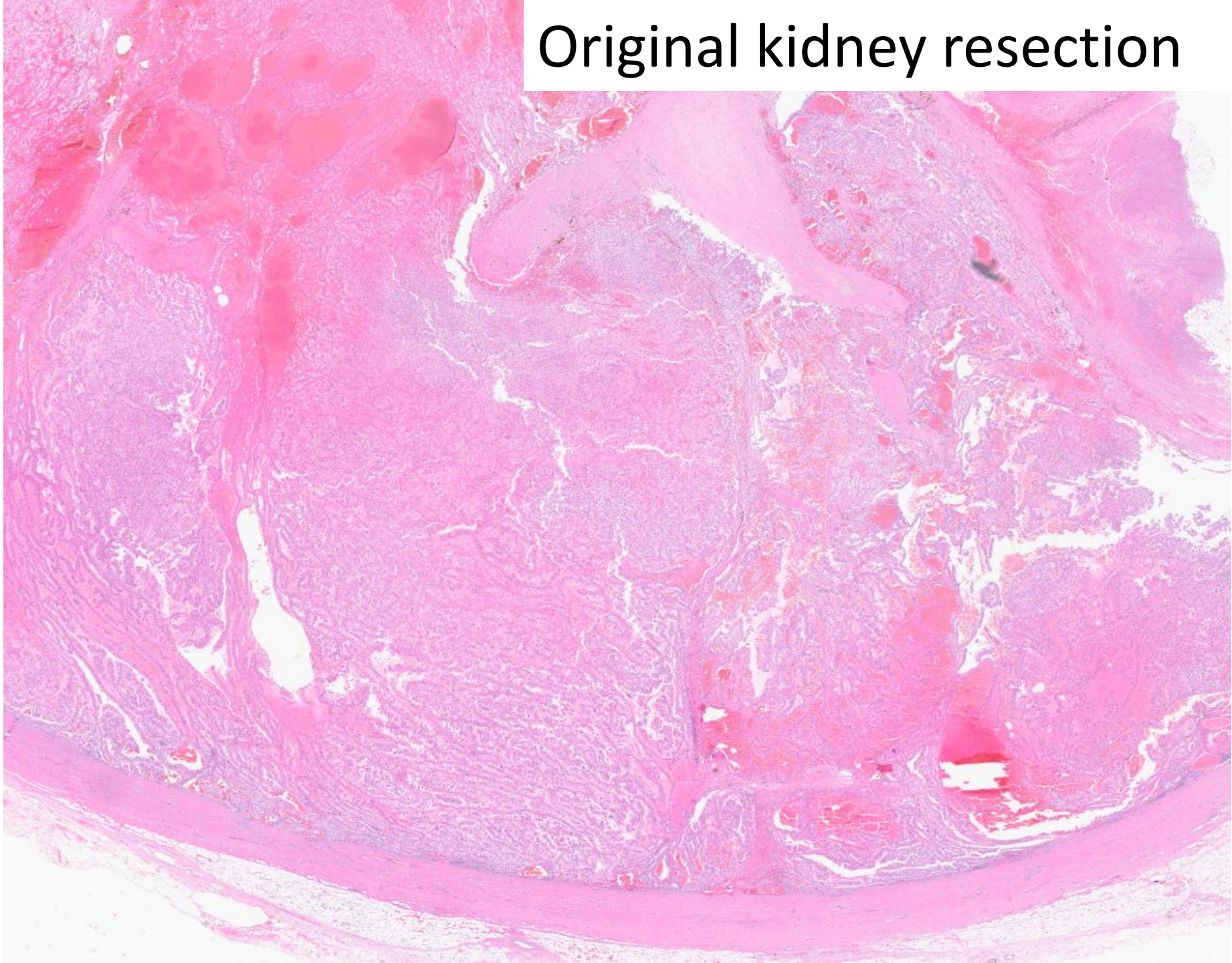

Original kidney resection



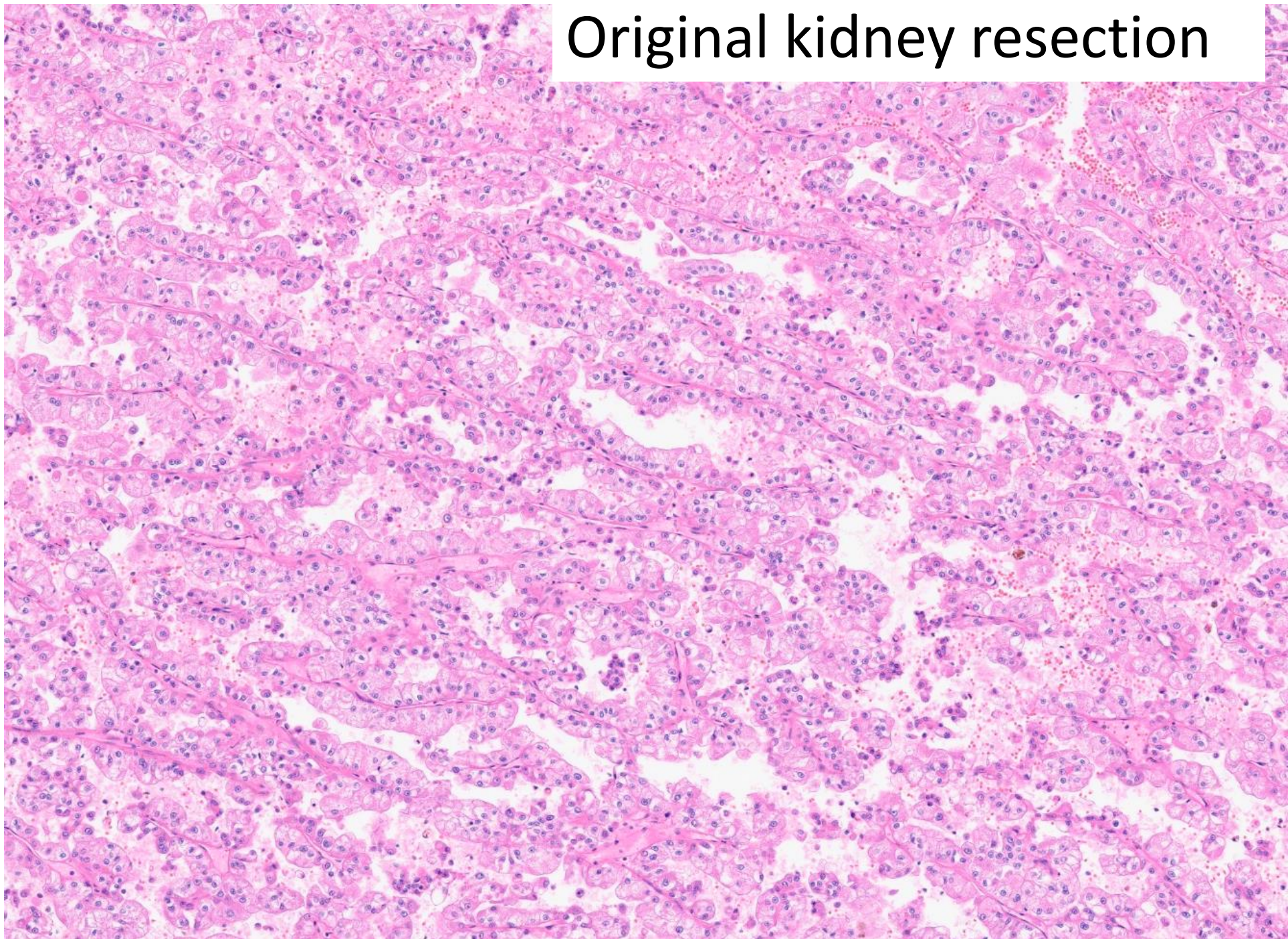

Original kidney resection



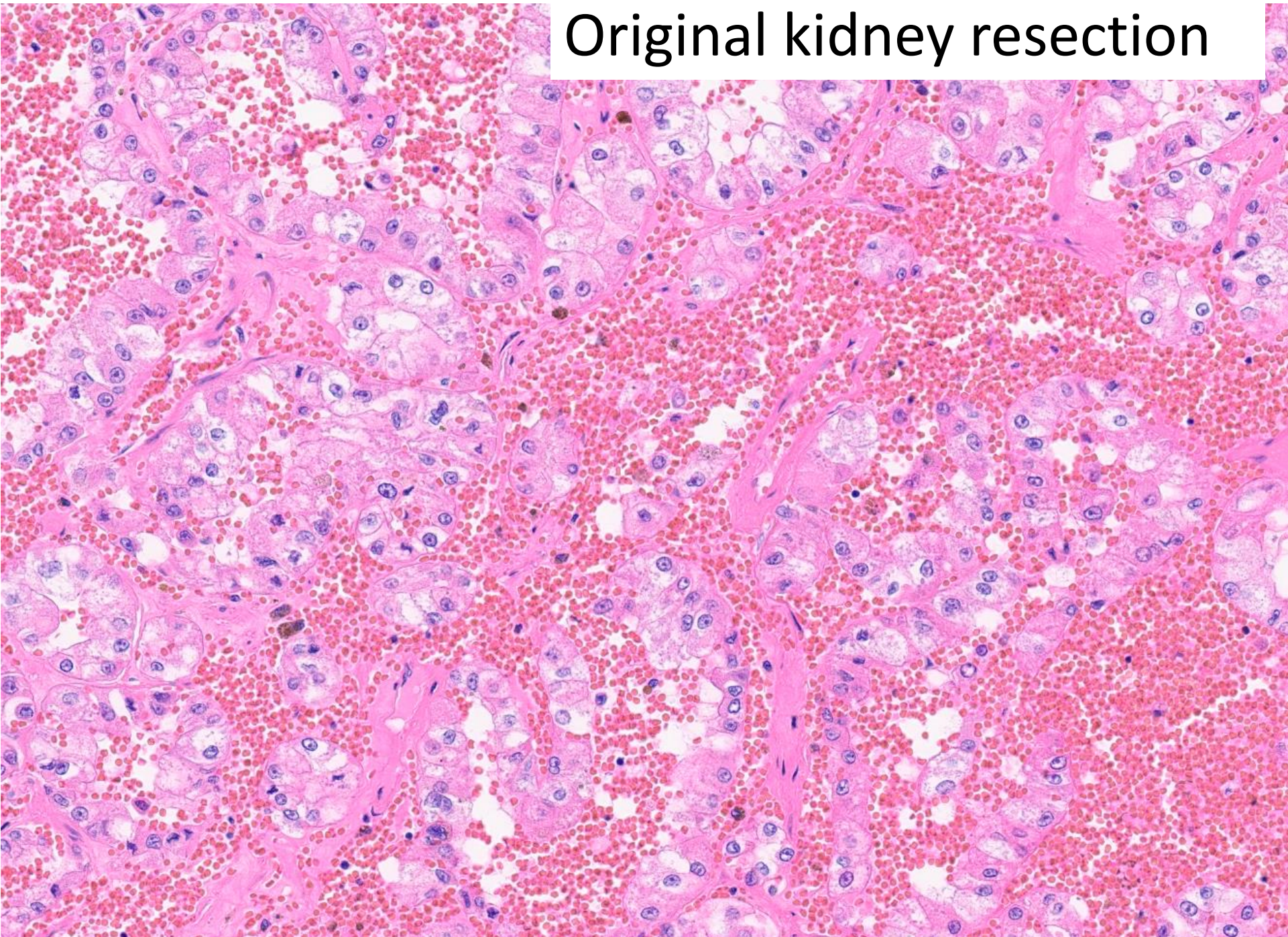

Original kidney resection



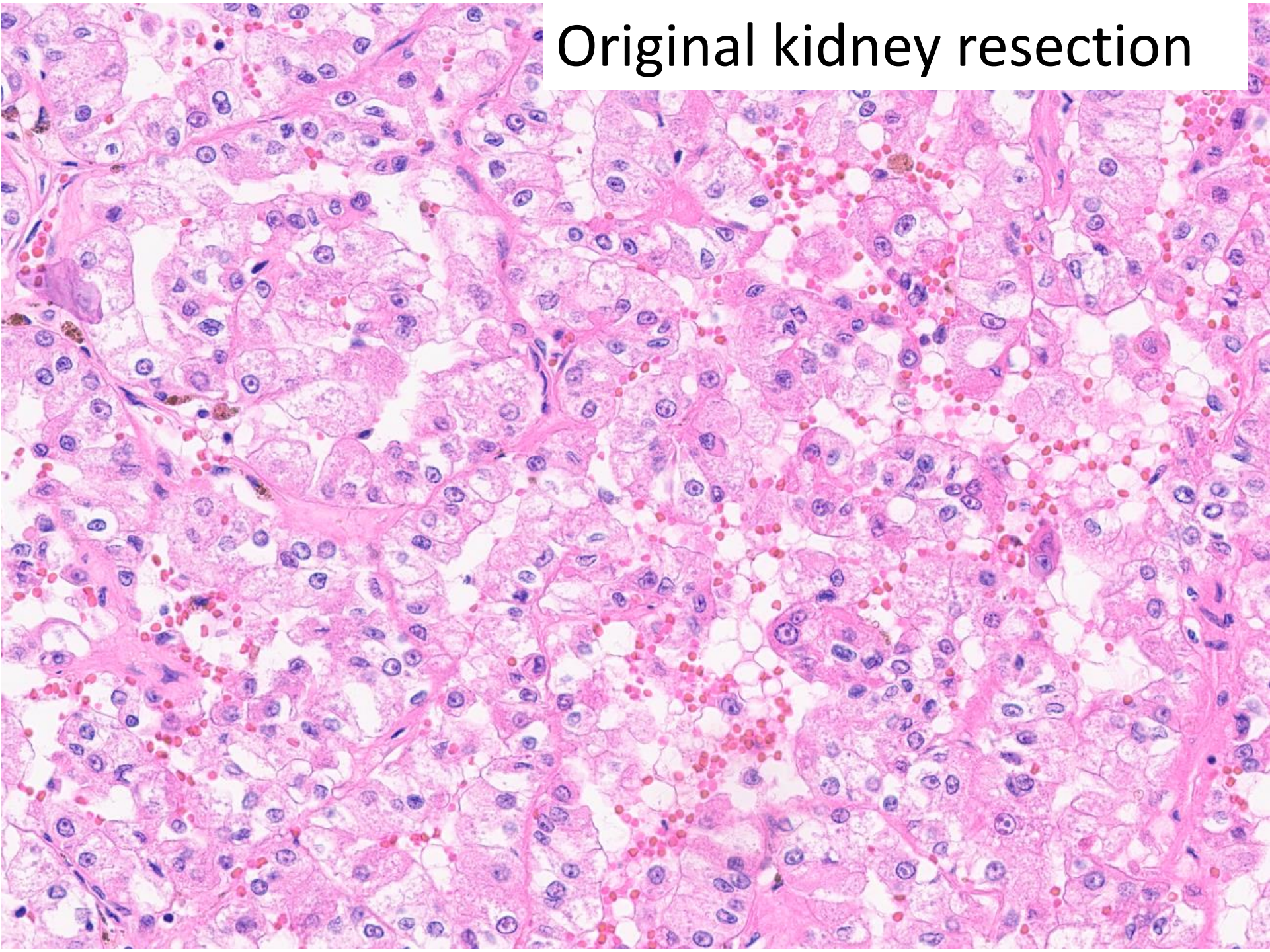

Retroperitoneal mass biopsy



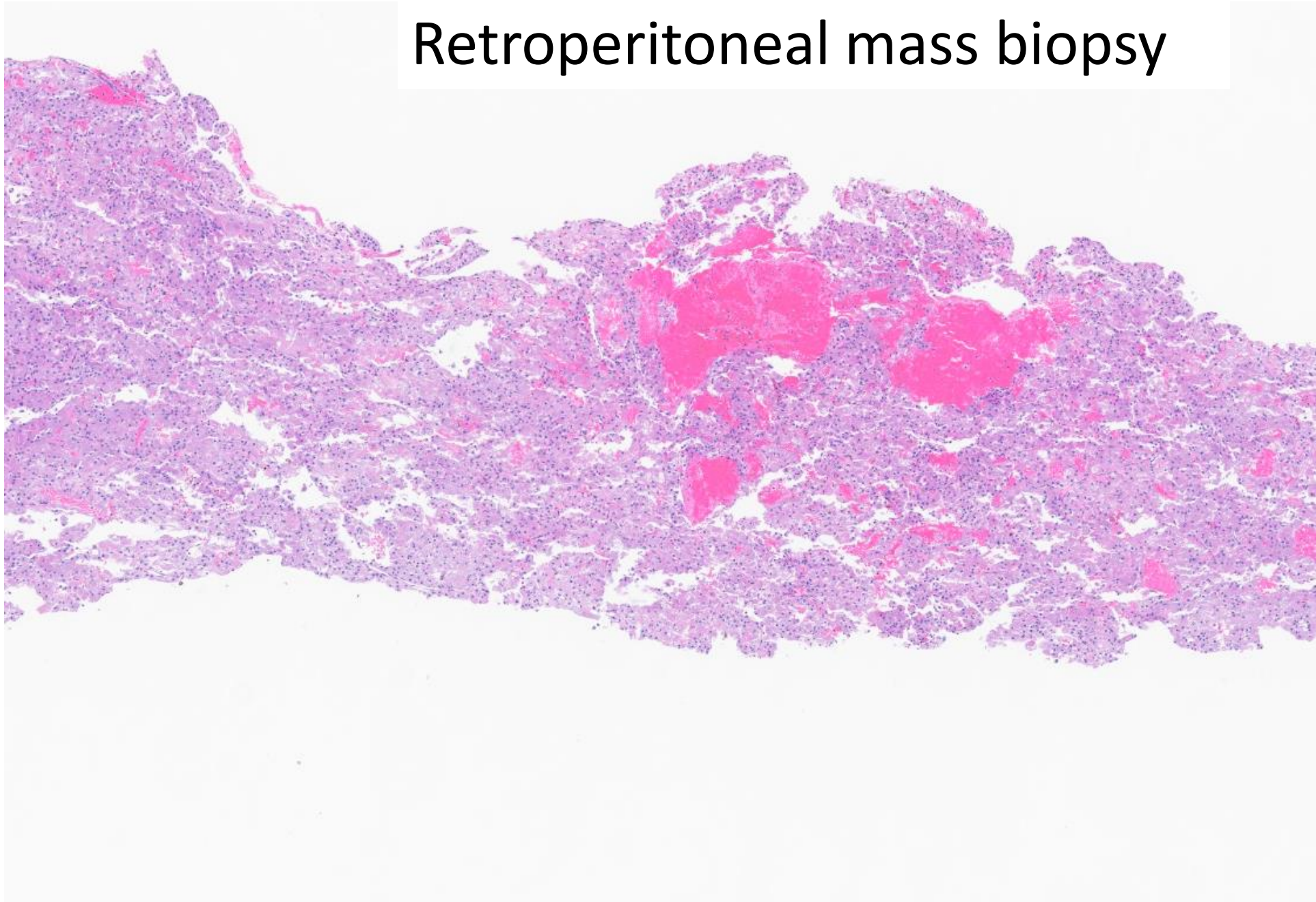

Retroperitoneal mass biopsy

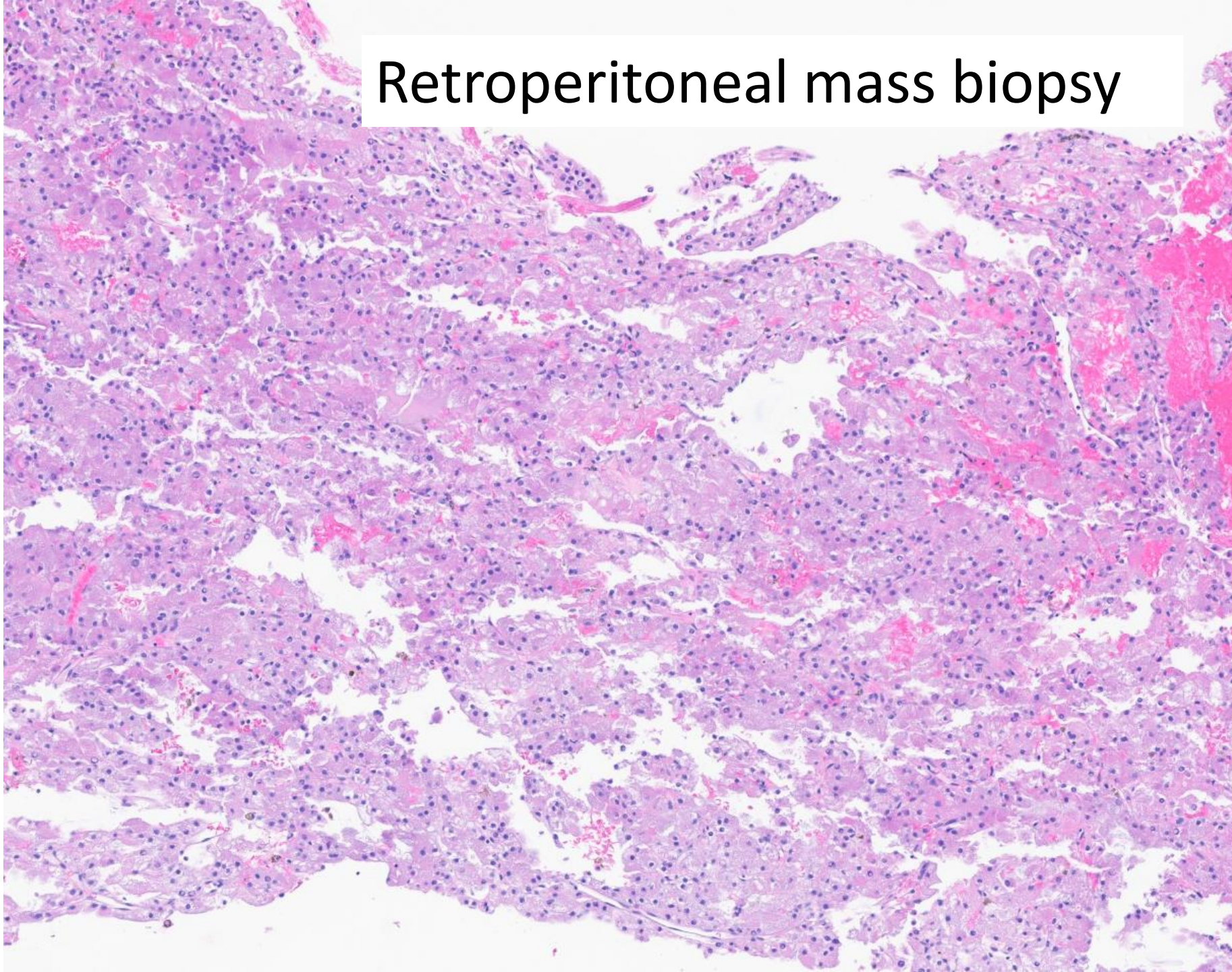

Retroperitoneal mass biopsy



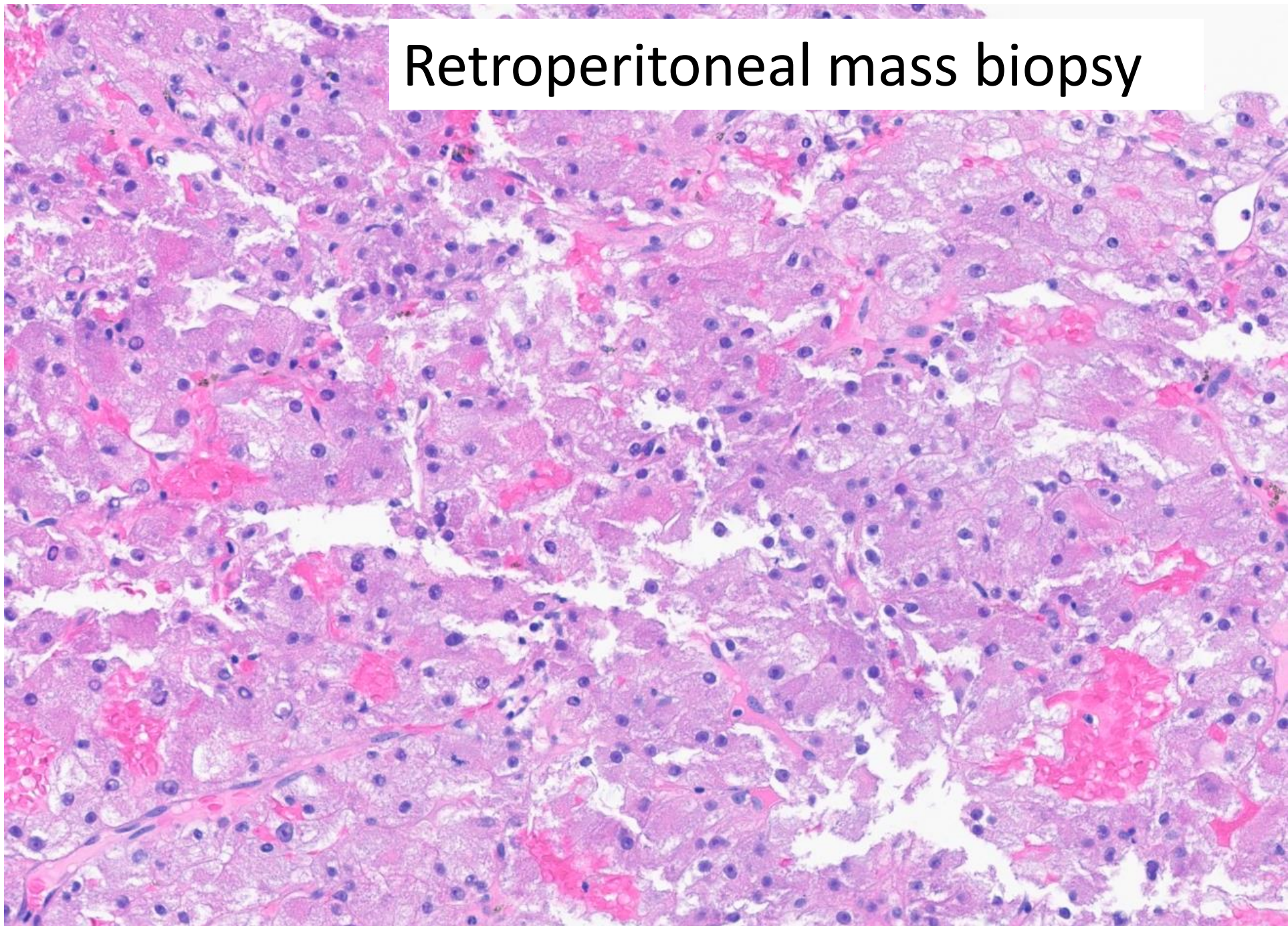

Retroperitoneal mass biopsy

TRIM63 ISH



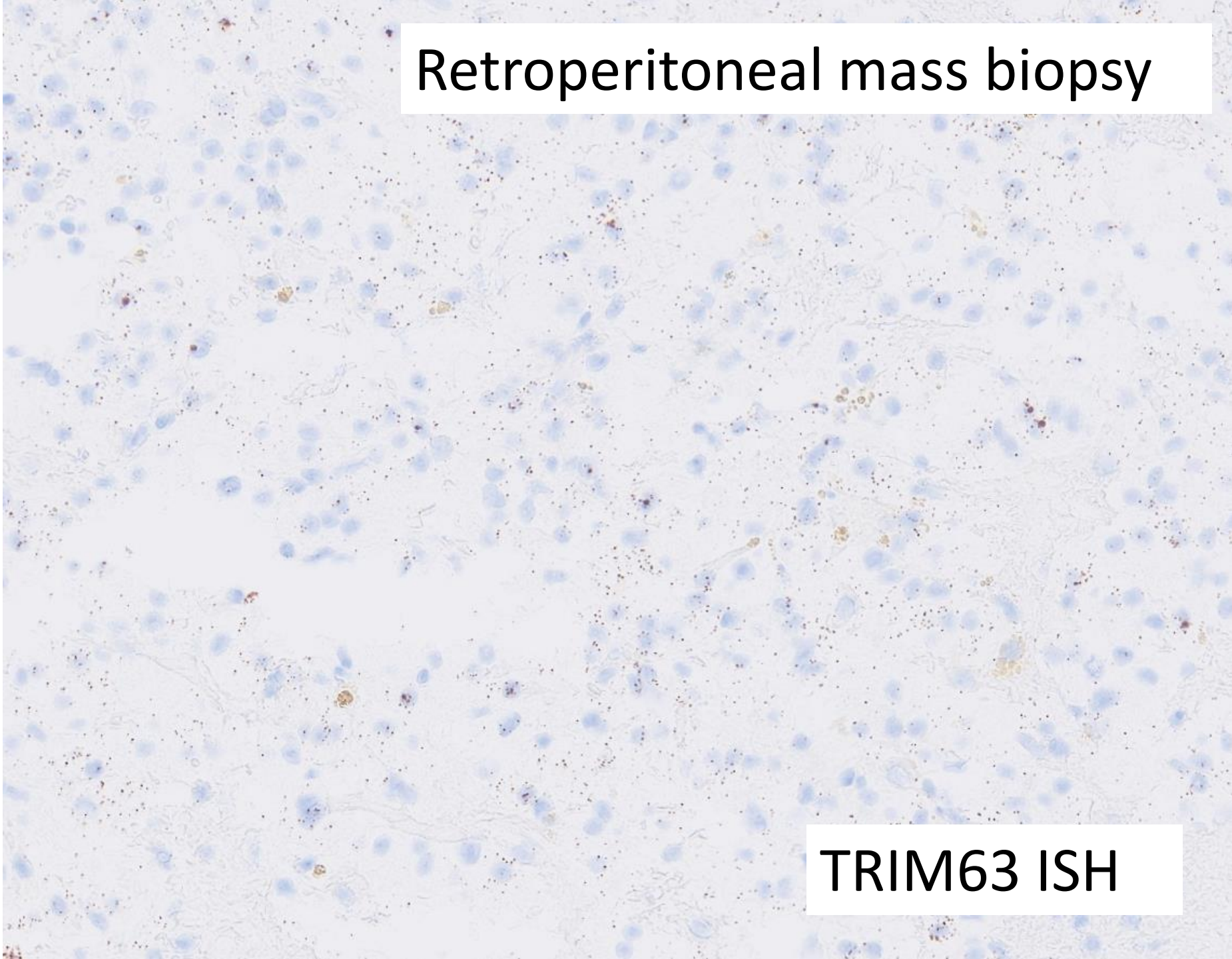

DIAGNOSIS?

26-1004

Emily Chan; Stanford

60-year-old man with hypertension, normal appearing adrenal glands on imaging, adrenal vein sampling lateralizing to left adrenal gland. Left adrenalectomy











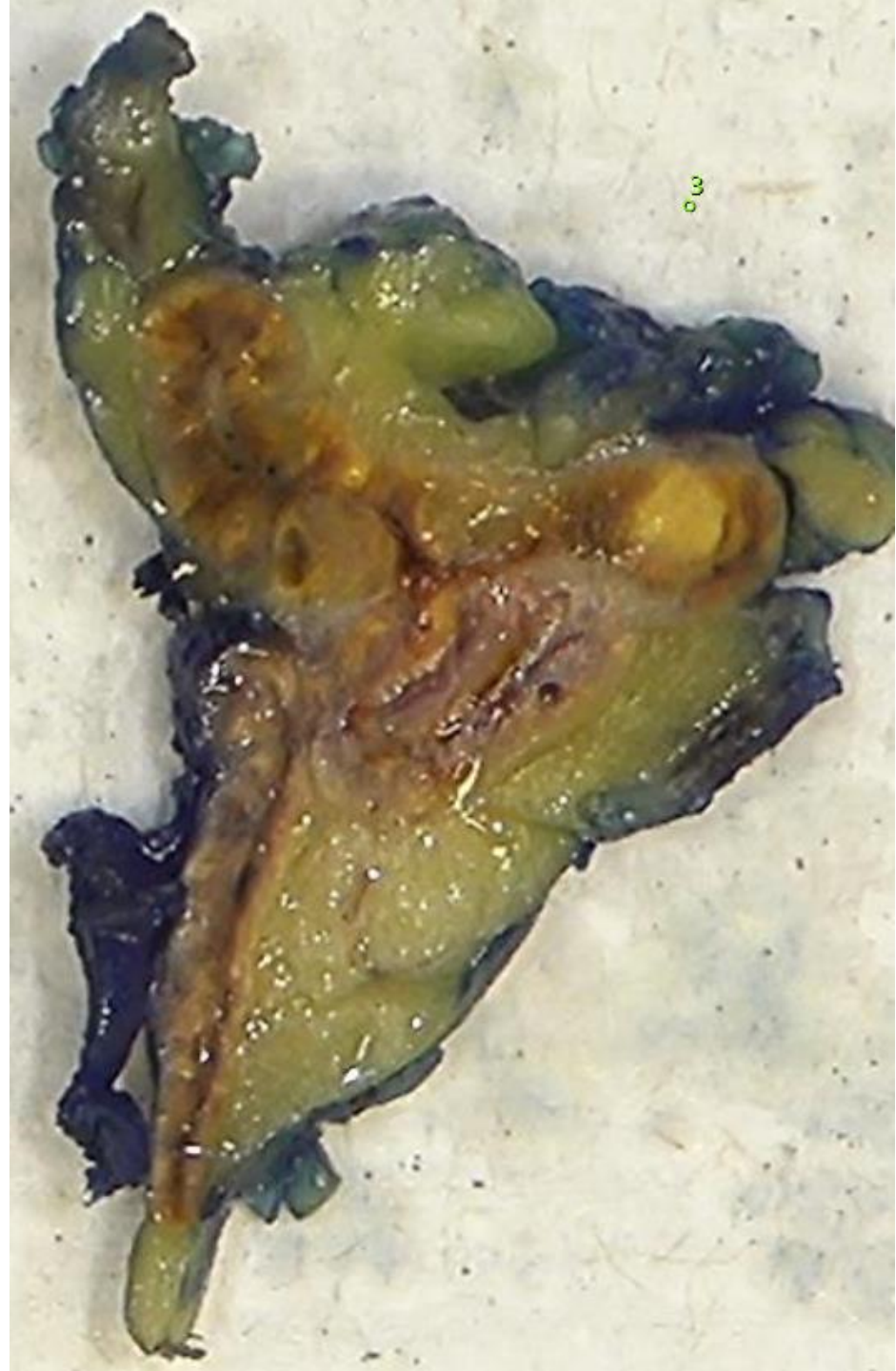

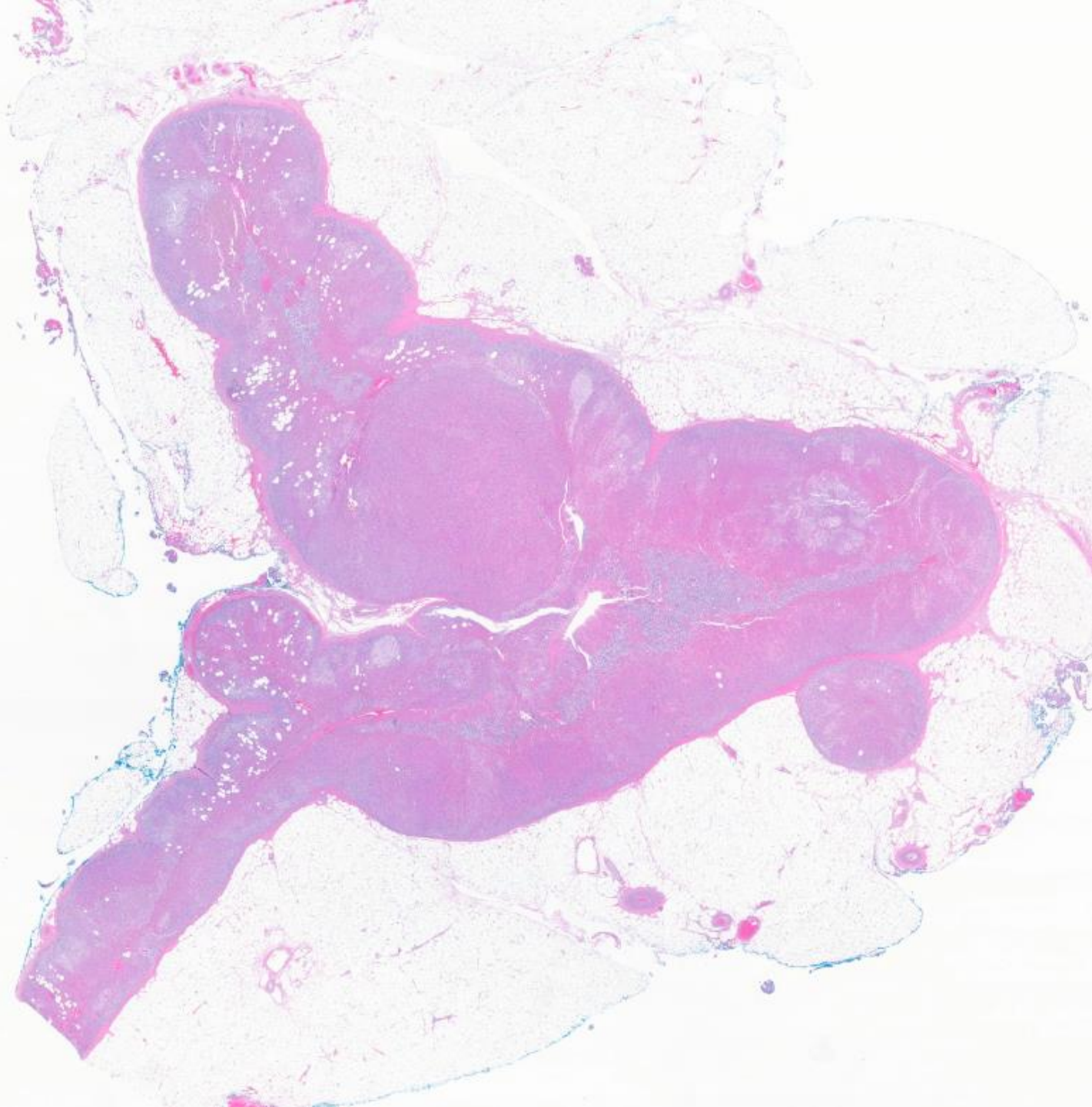

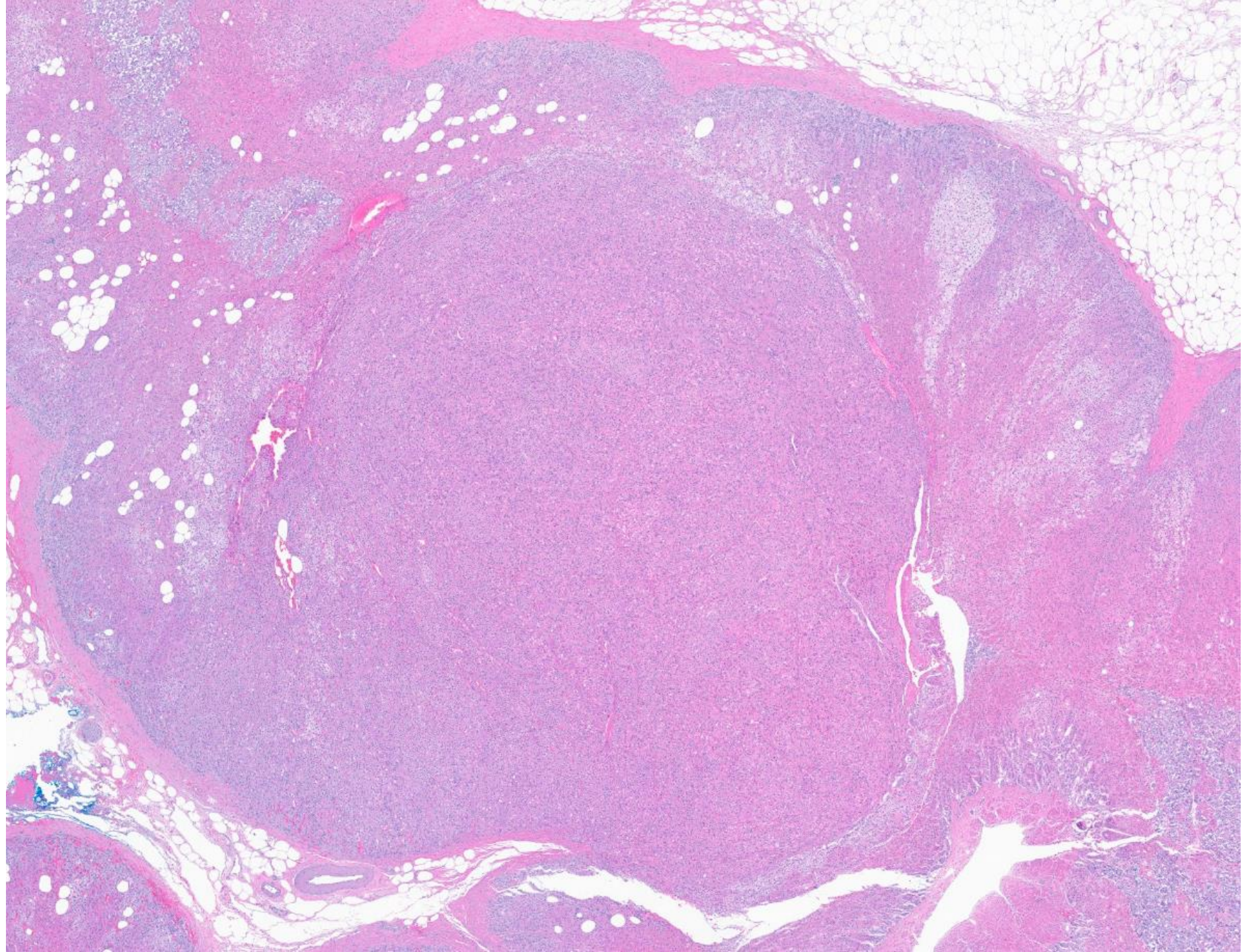

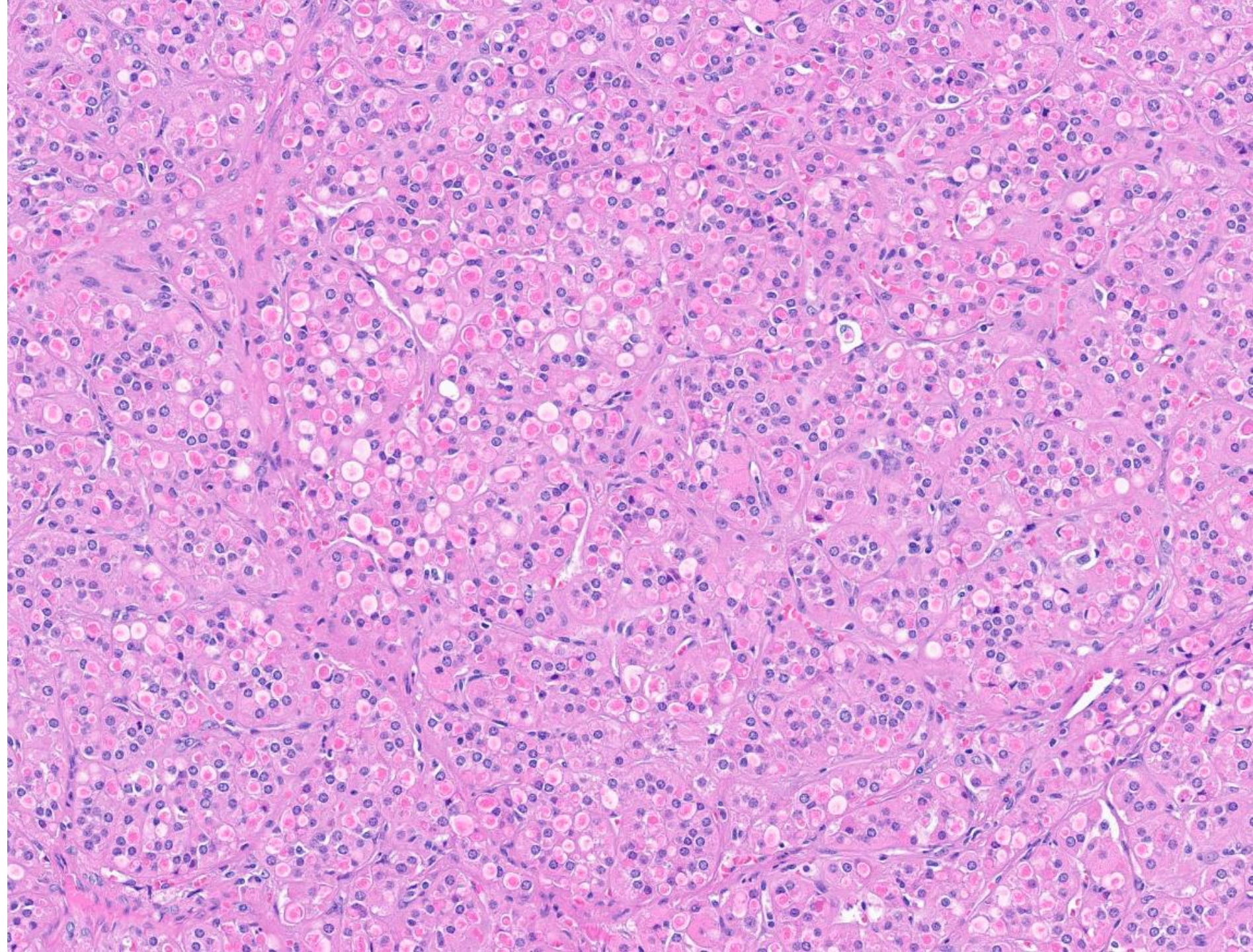

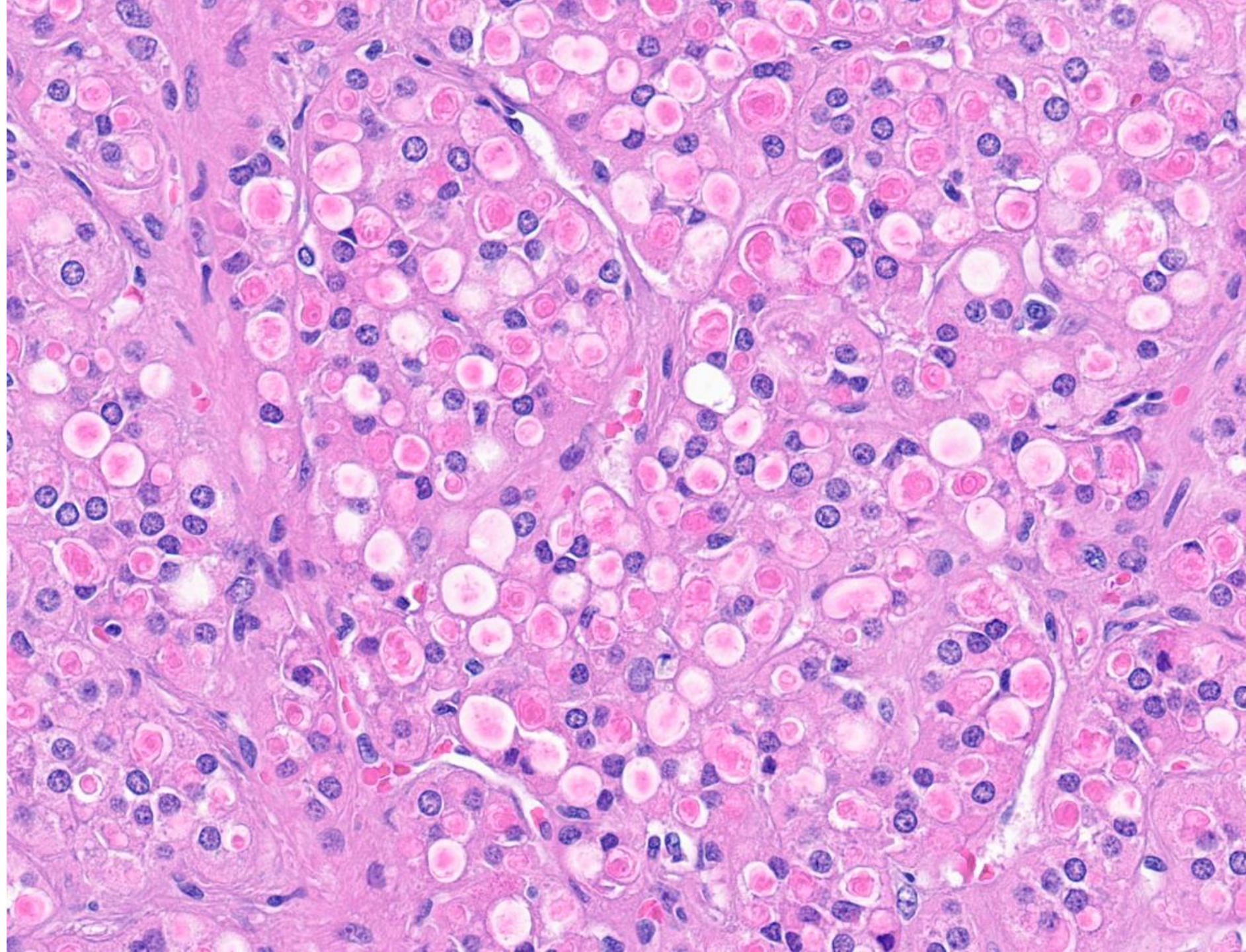

DIAGNOSIS?



26-1005

Harris Goodman; Alameda Health System

30 year old man with a 3-month history and both painful and non-painful lesions involving the hands and feet. Physical Examination: healthy-appearing, with retiform purpura of both lower extremities.

Physical Examination:

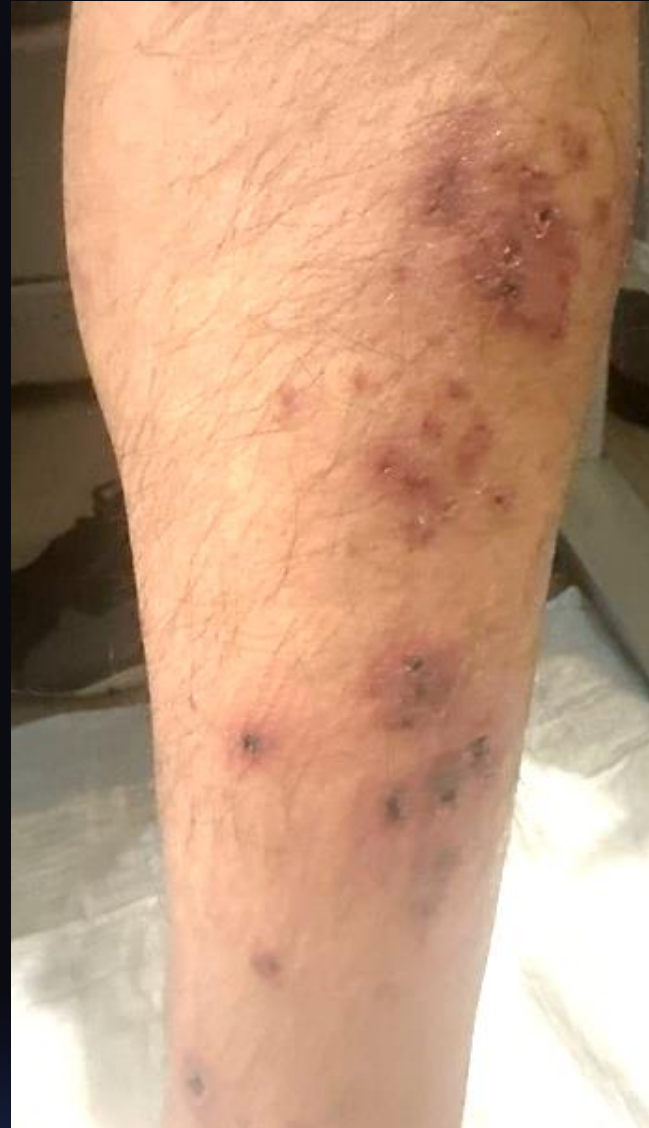

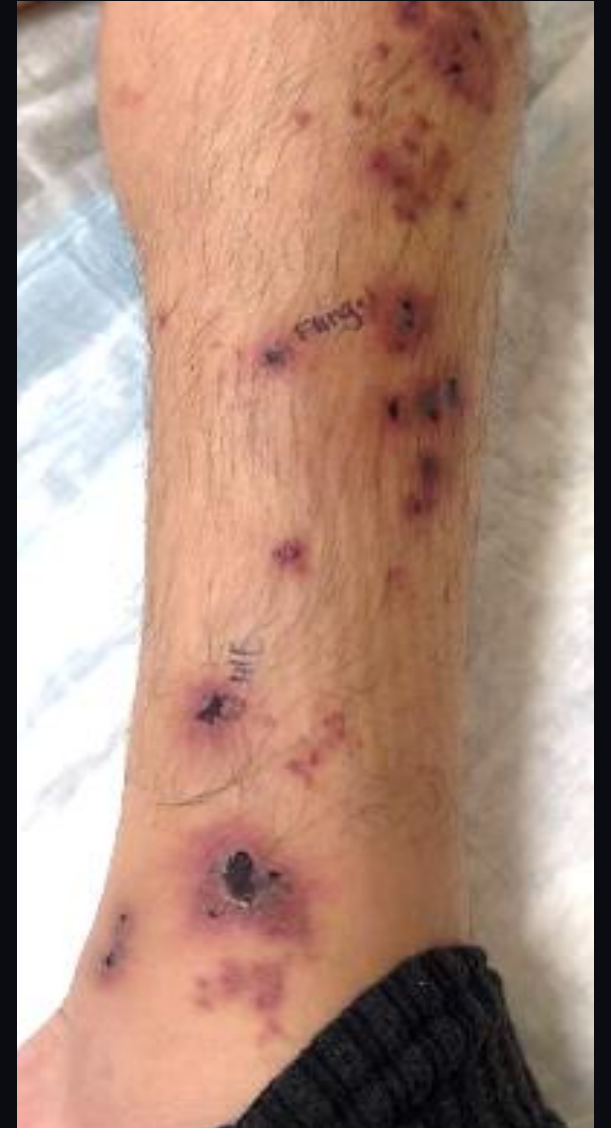

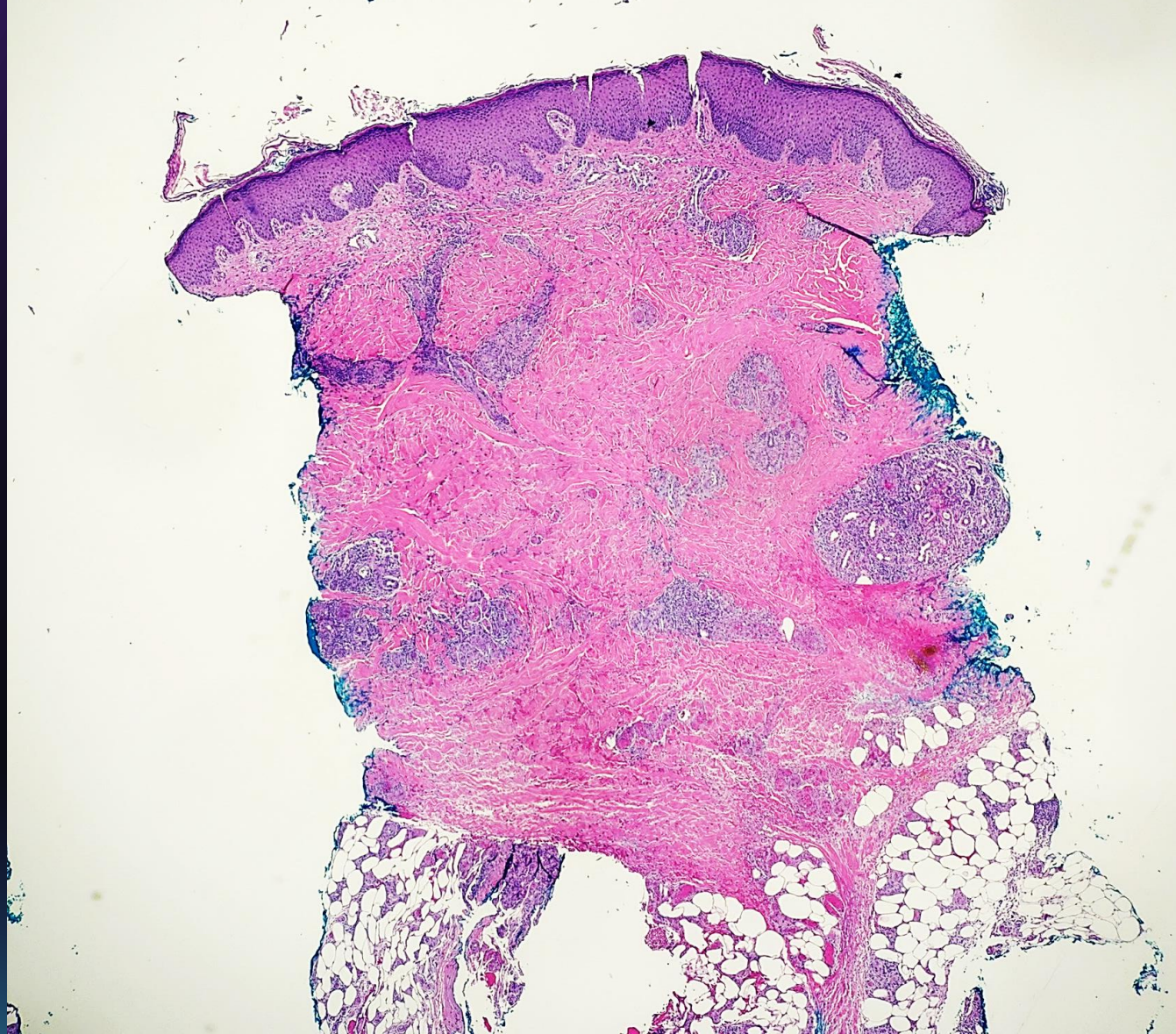

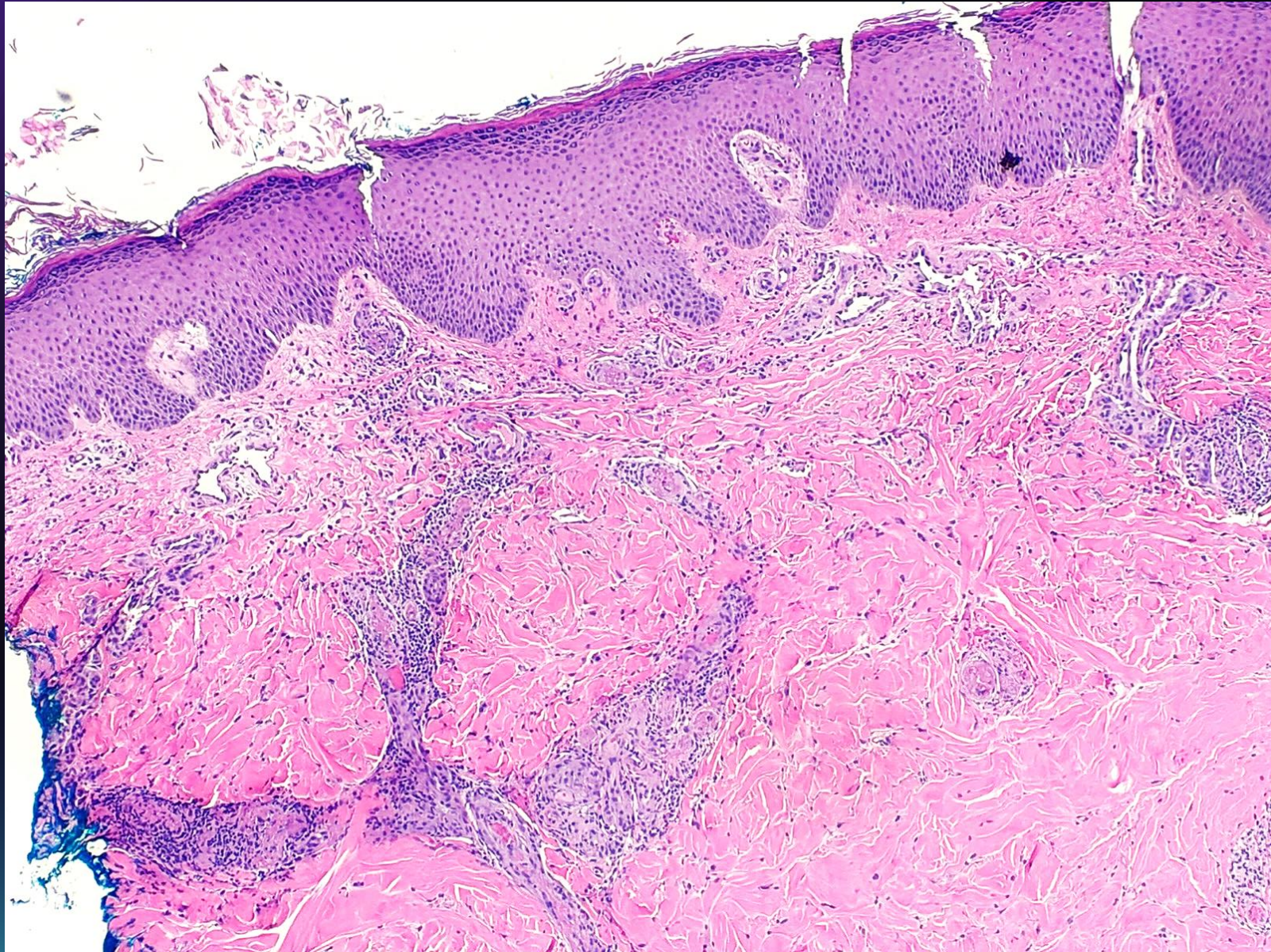

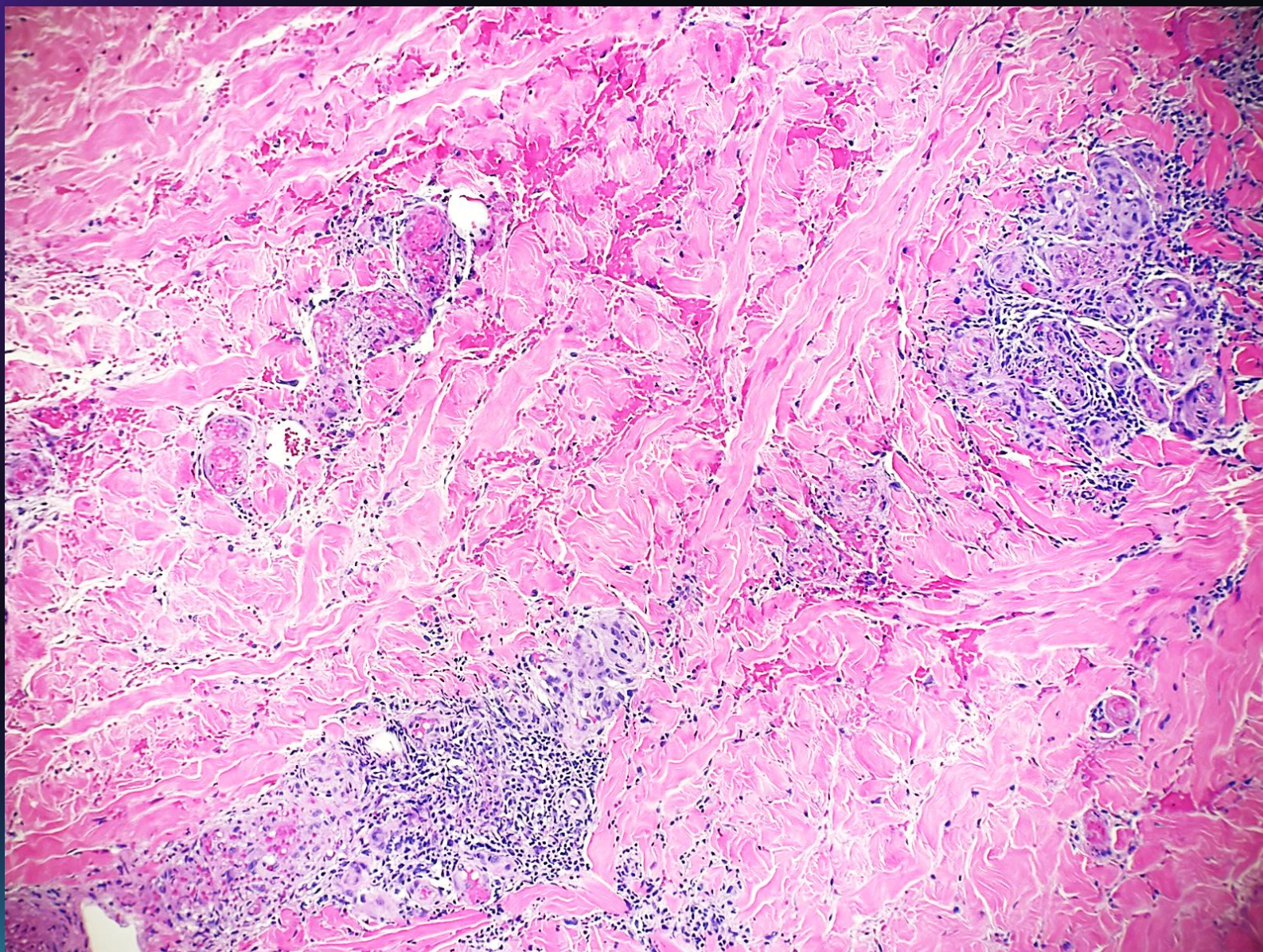

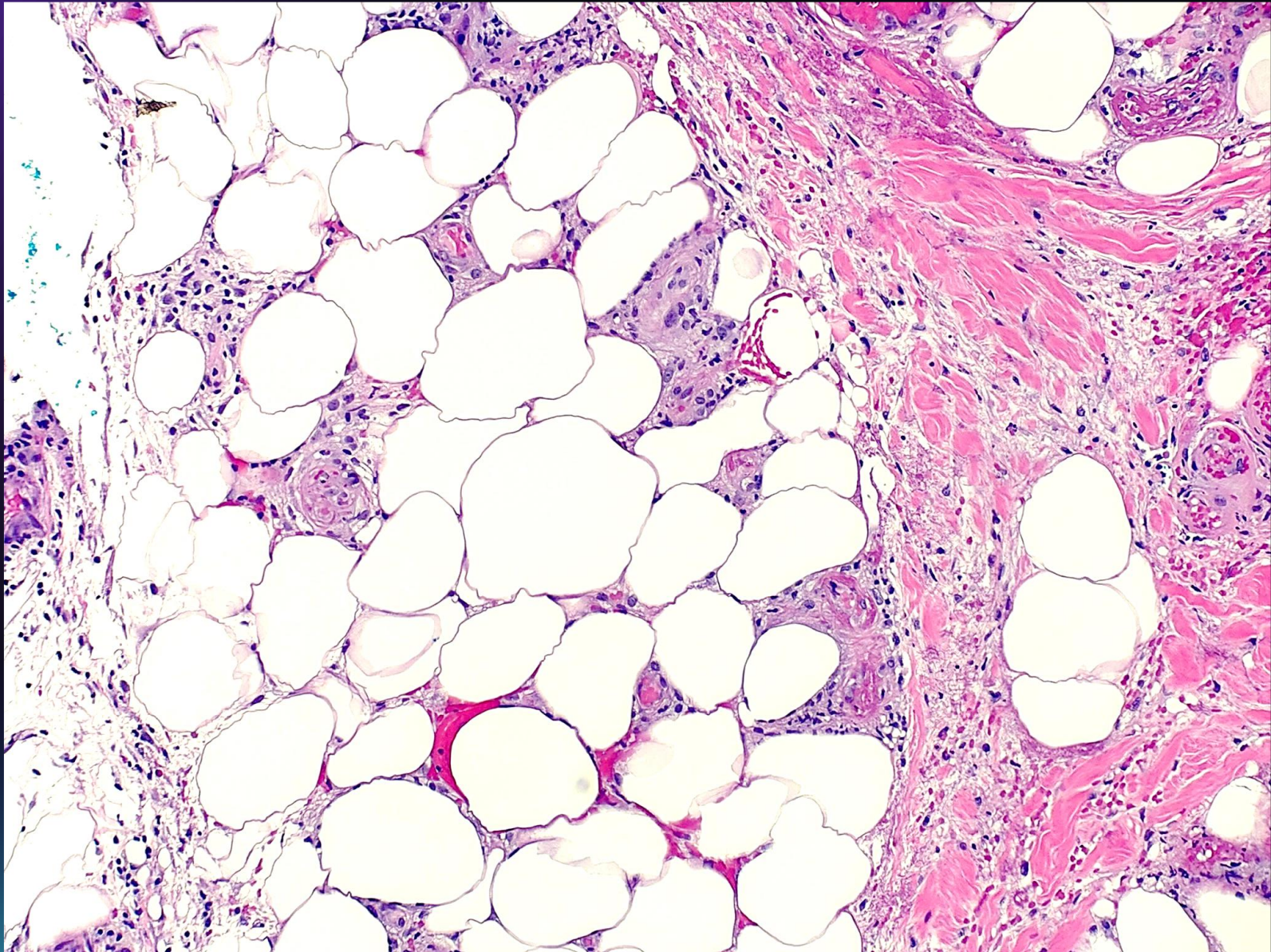

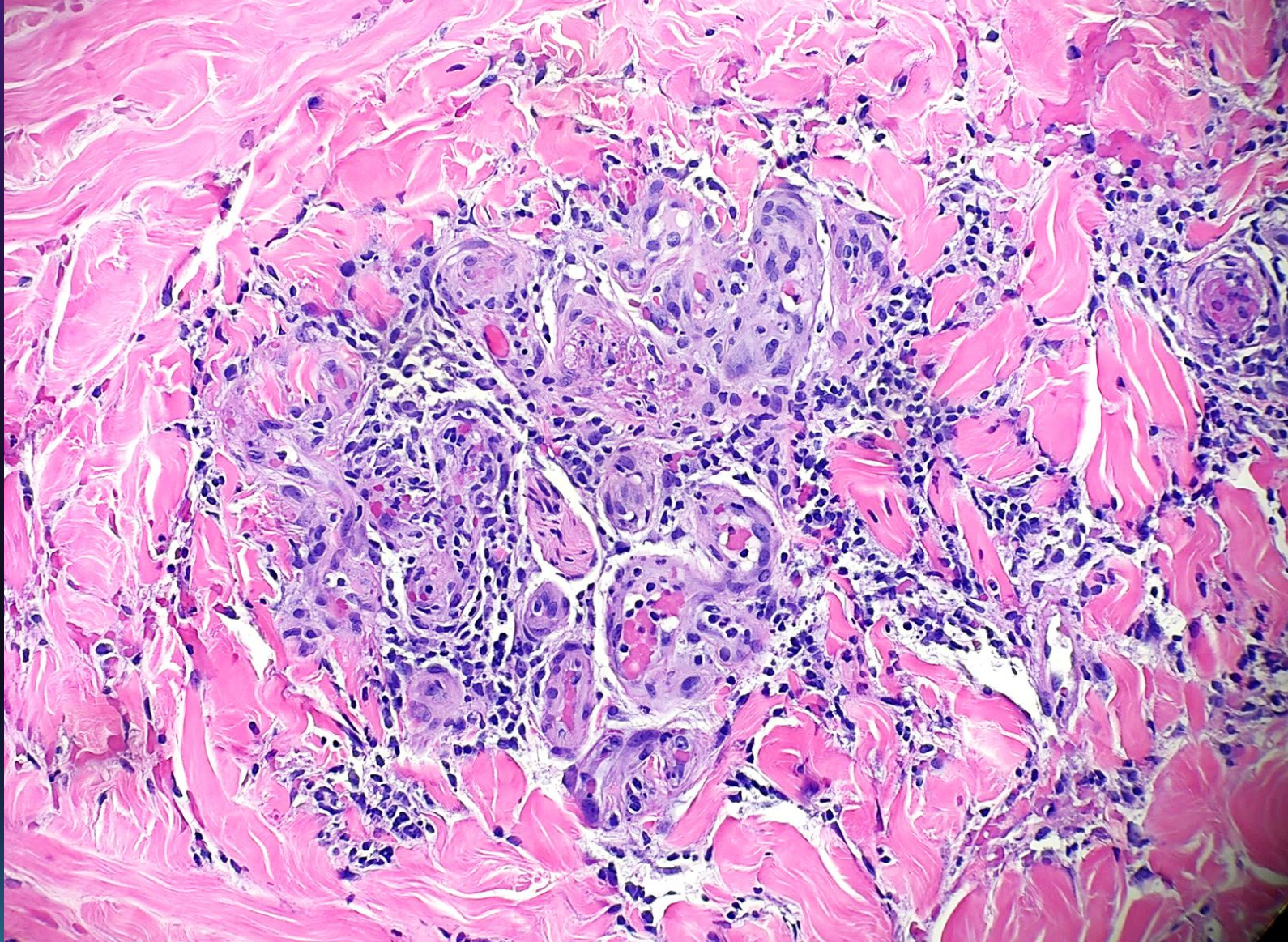

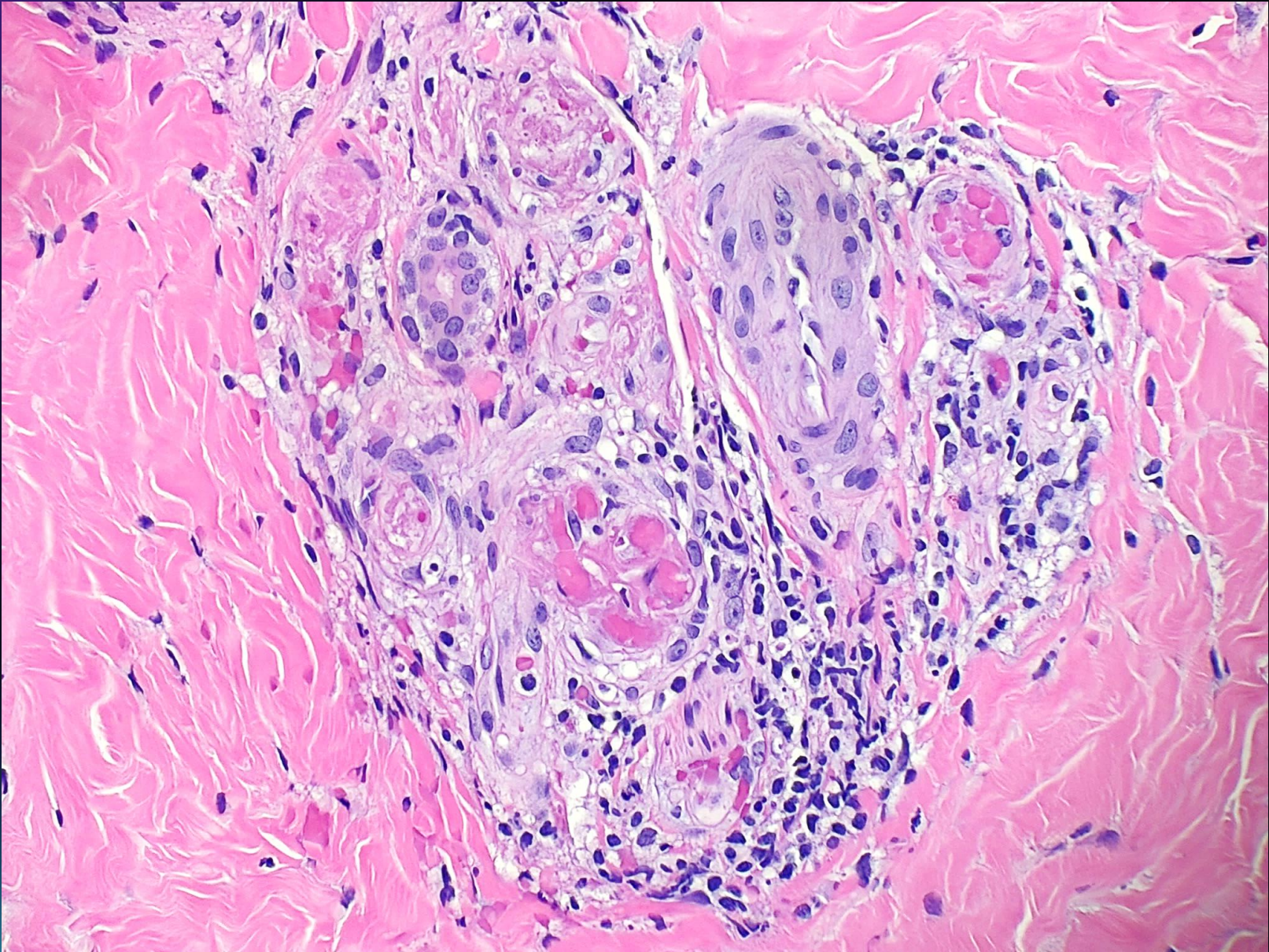

DIAGNOSIS?

26-1006

Hubert Lau; VA Palo Alto

60-year-old man with incidentally detected 8.5 cm renal mass on workup for unintentional weight loss

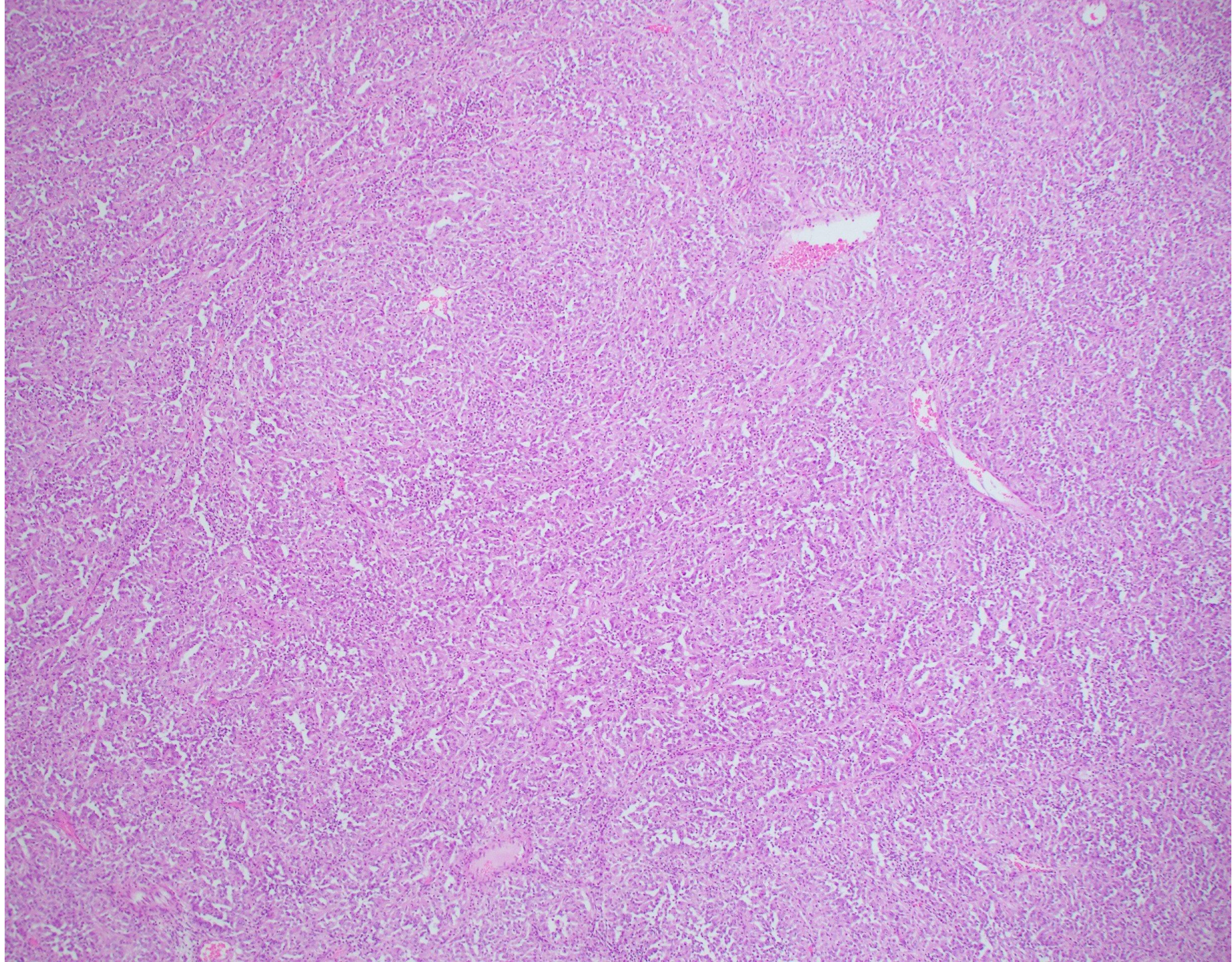

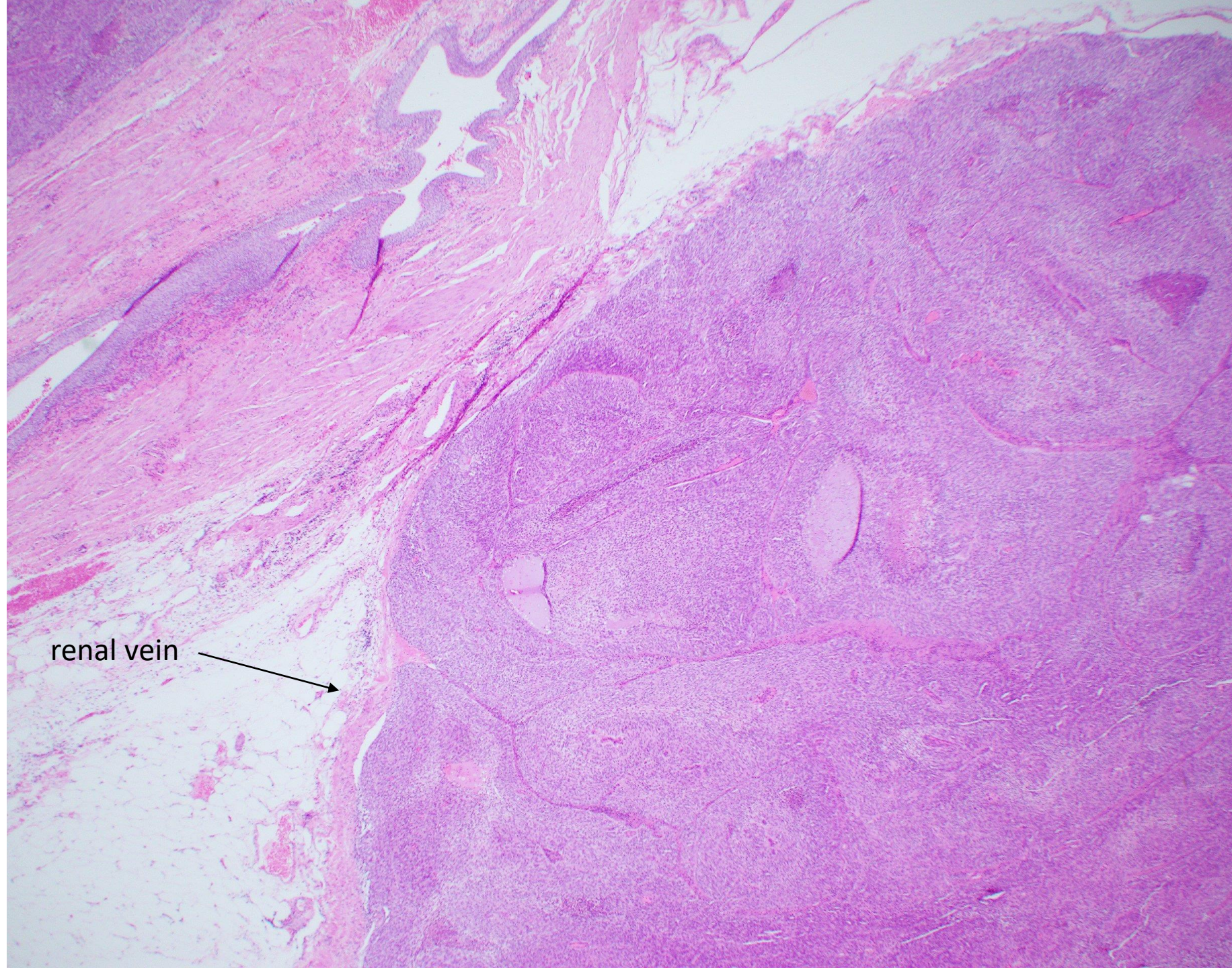

renal vein

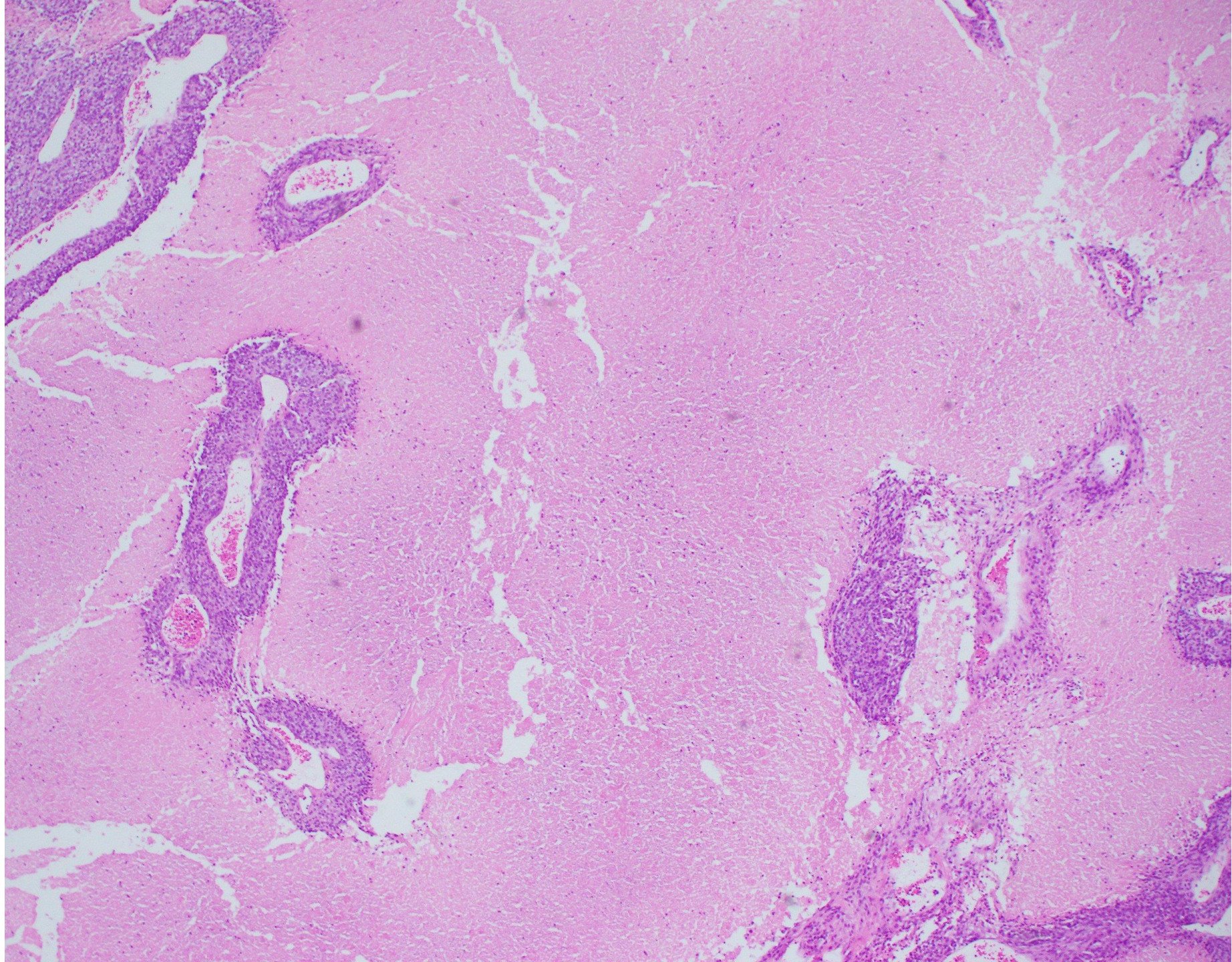

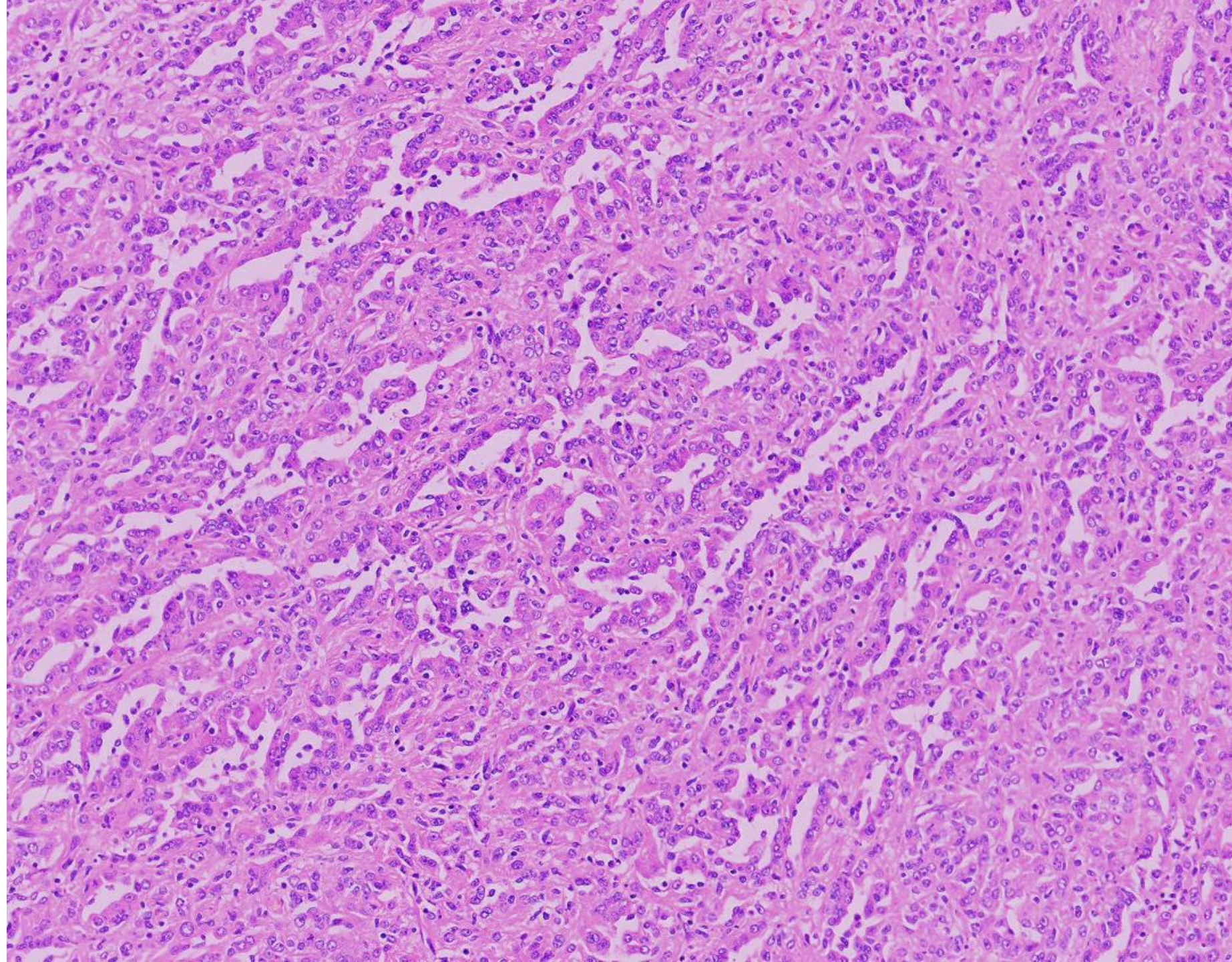

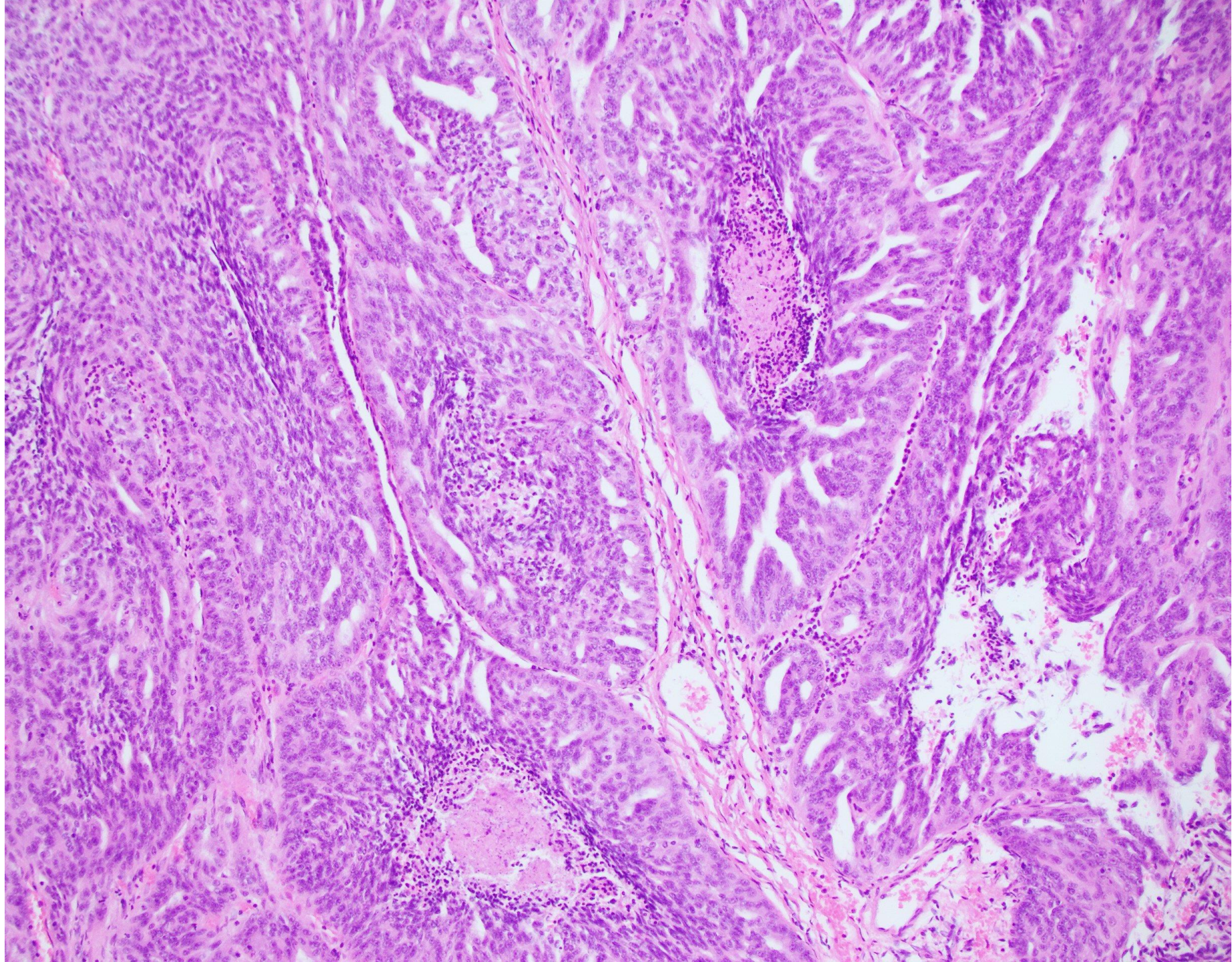

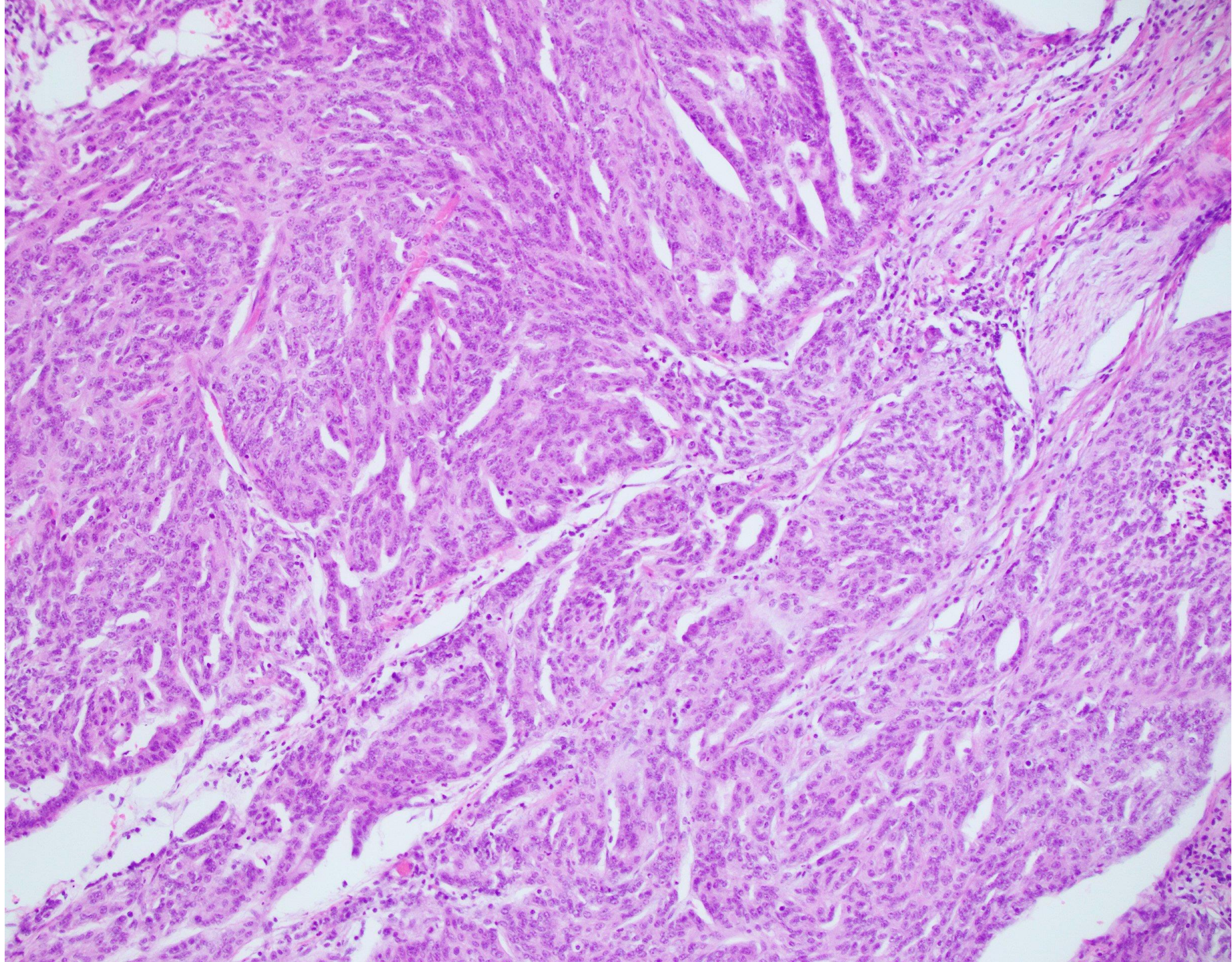

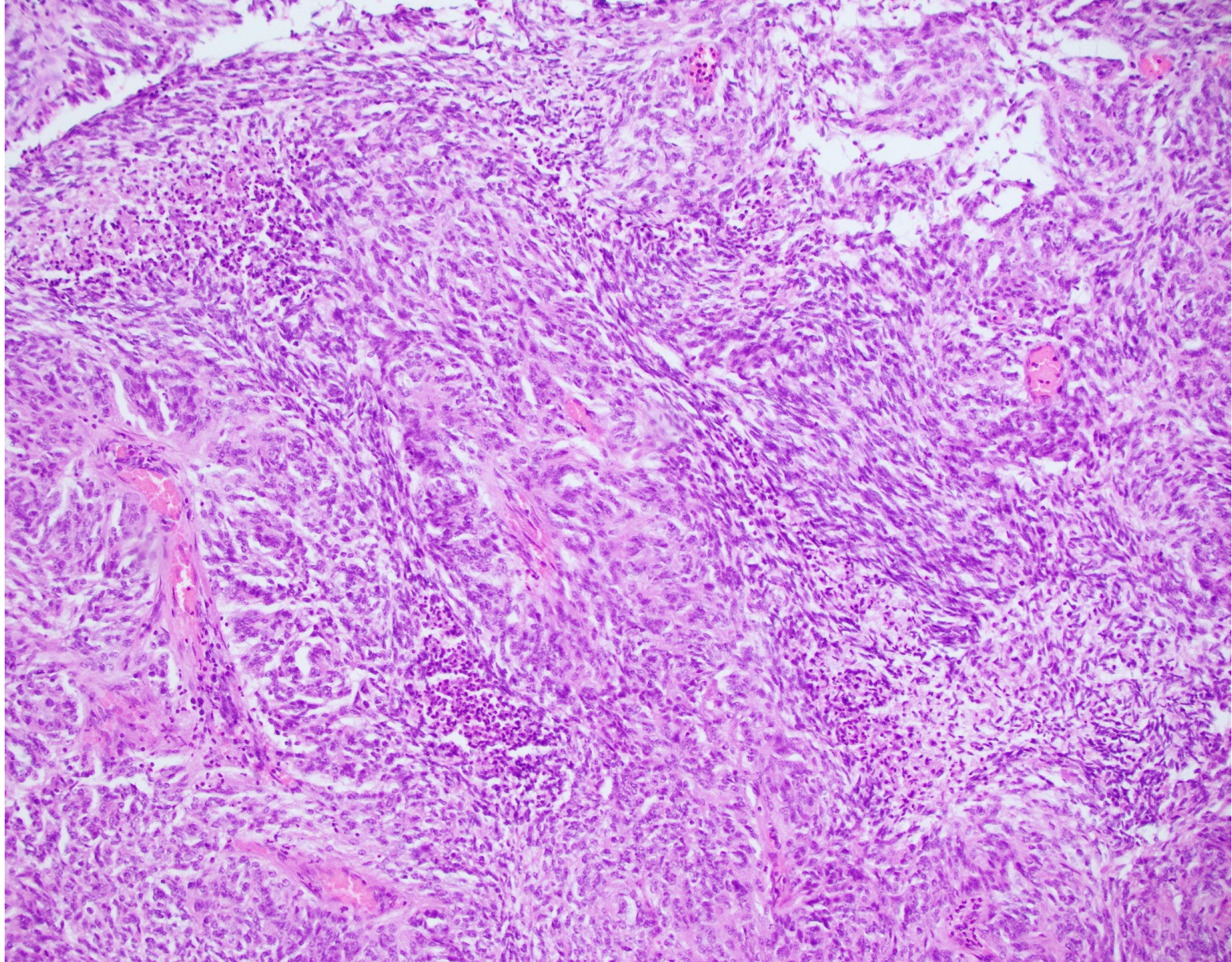

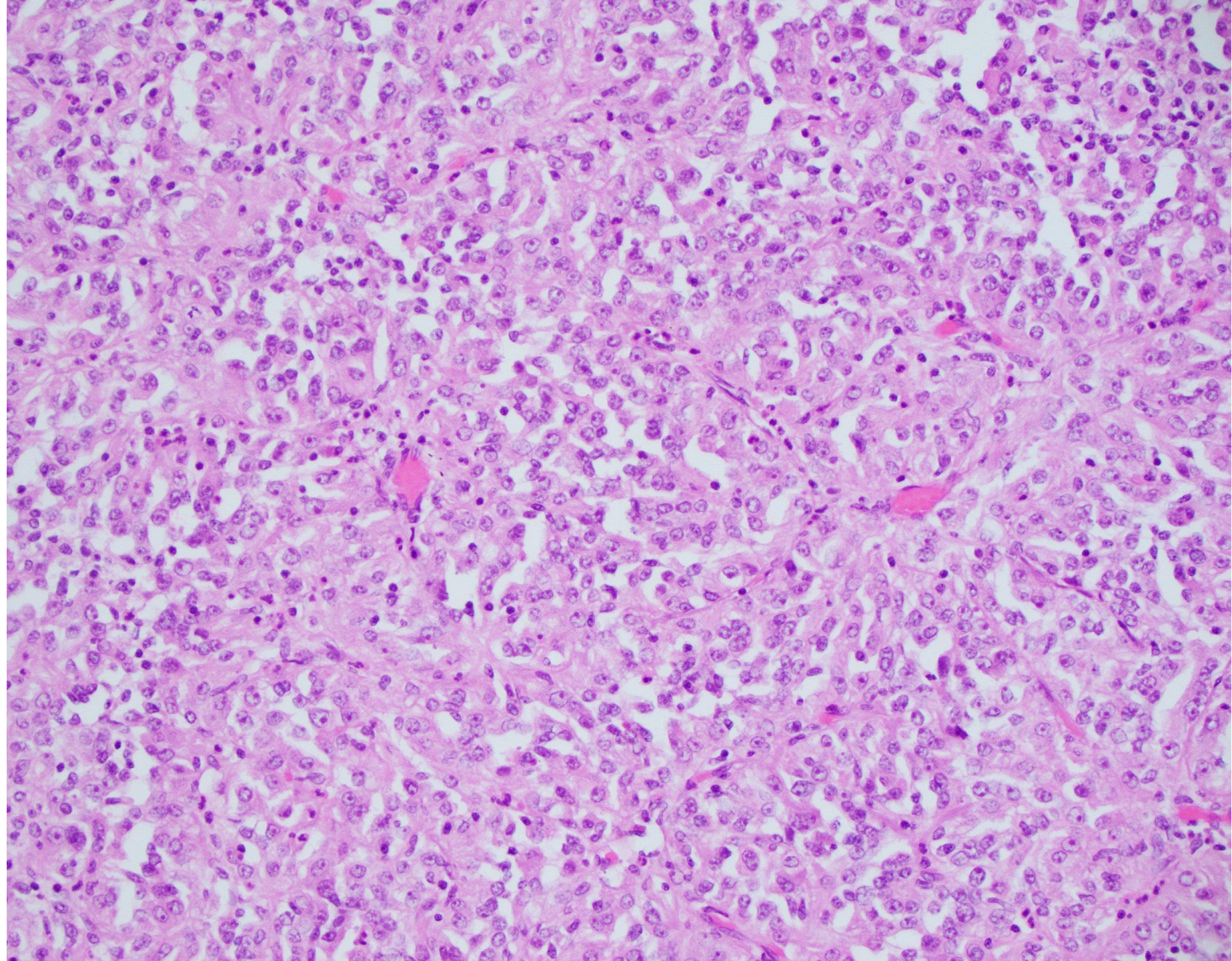

PAX8



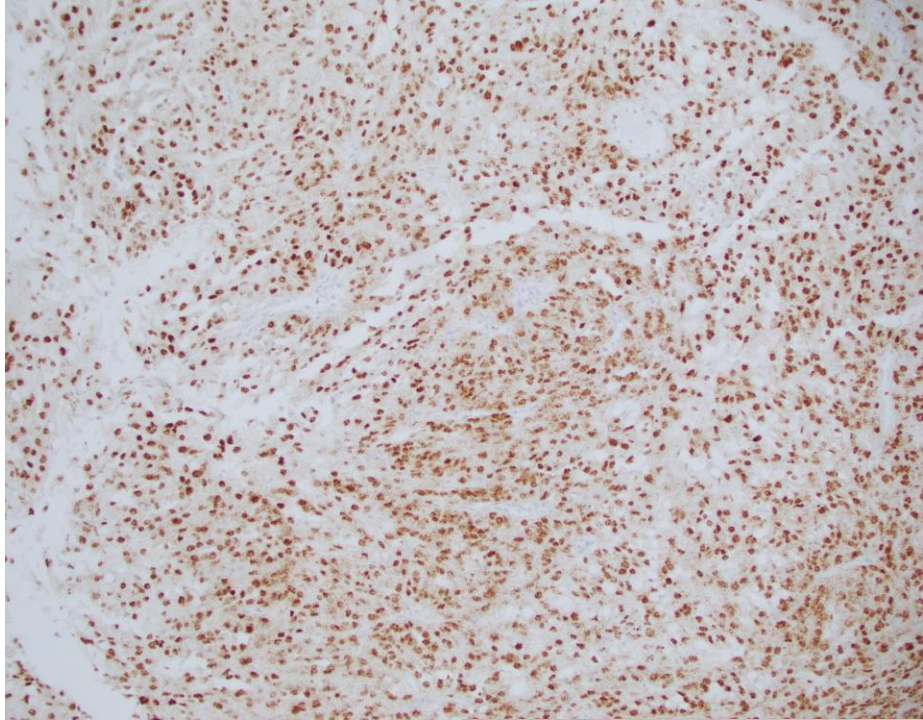

CA9



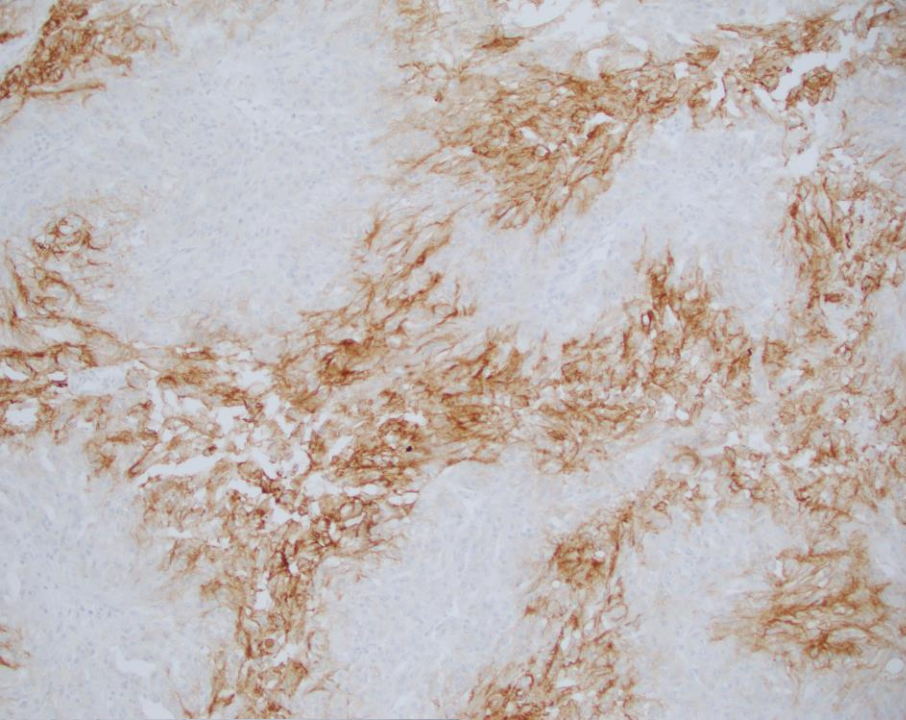

CK7



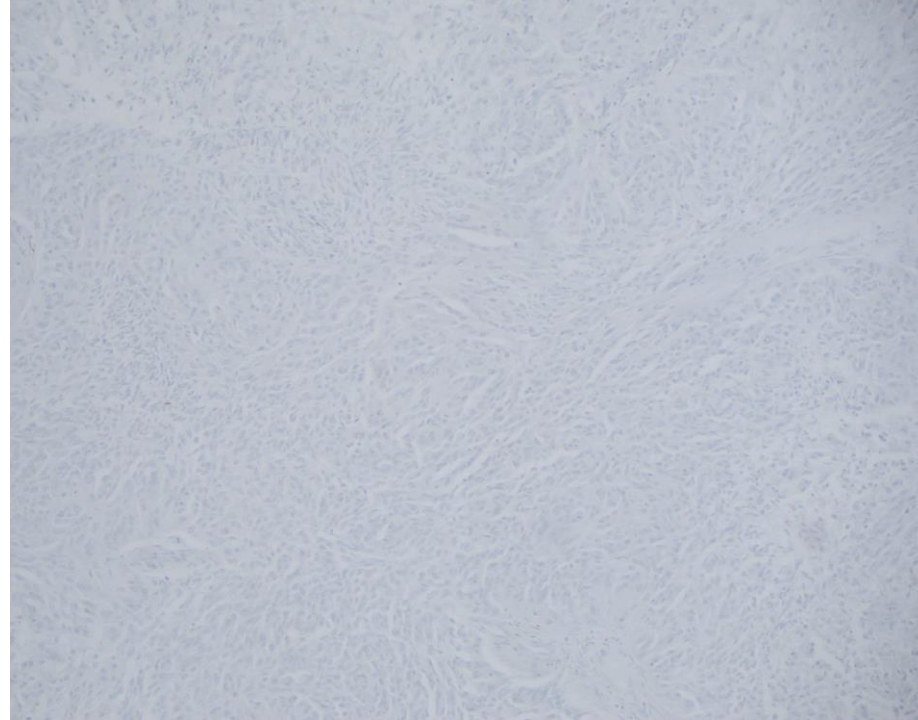

DIAGNOSIS?

26-1007

Megan Troxell; Stanford

Kidney donor Frozen Section from 35 year old male









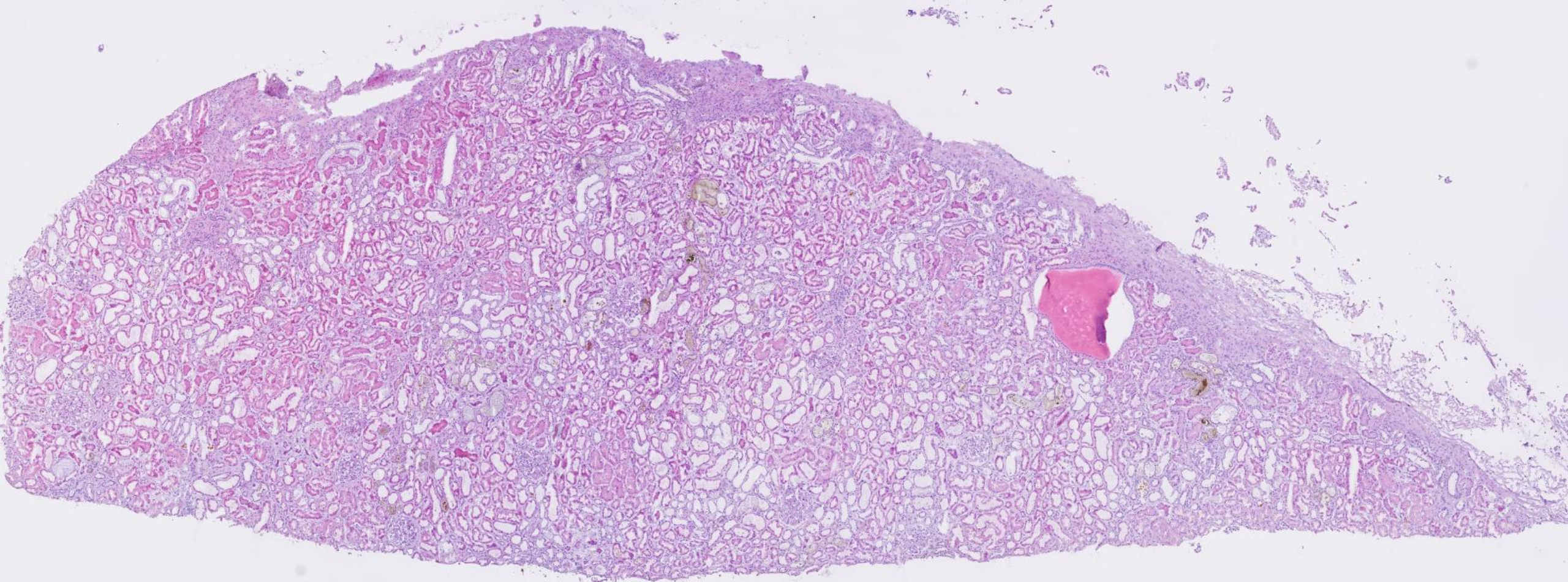

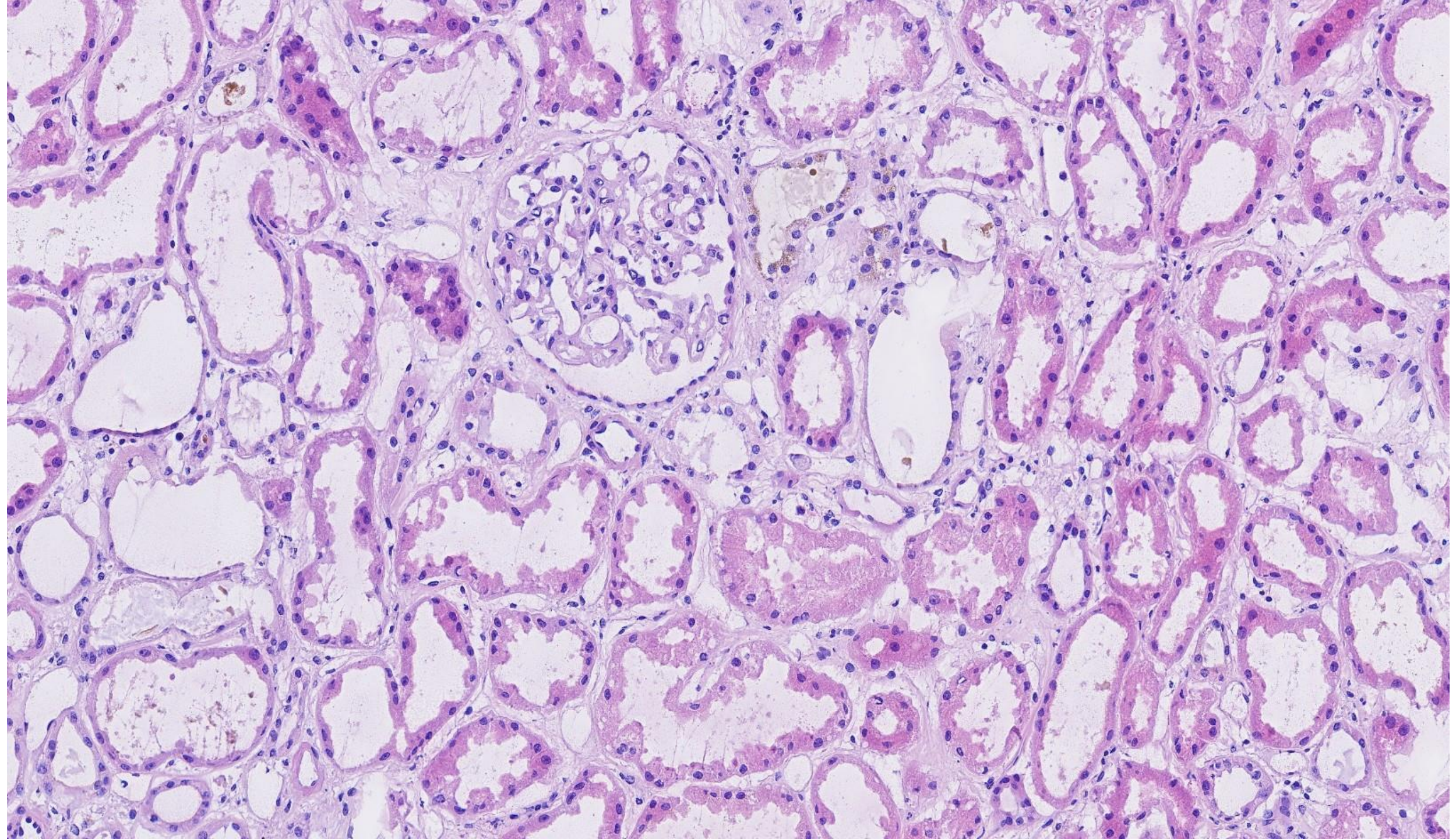

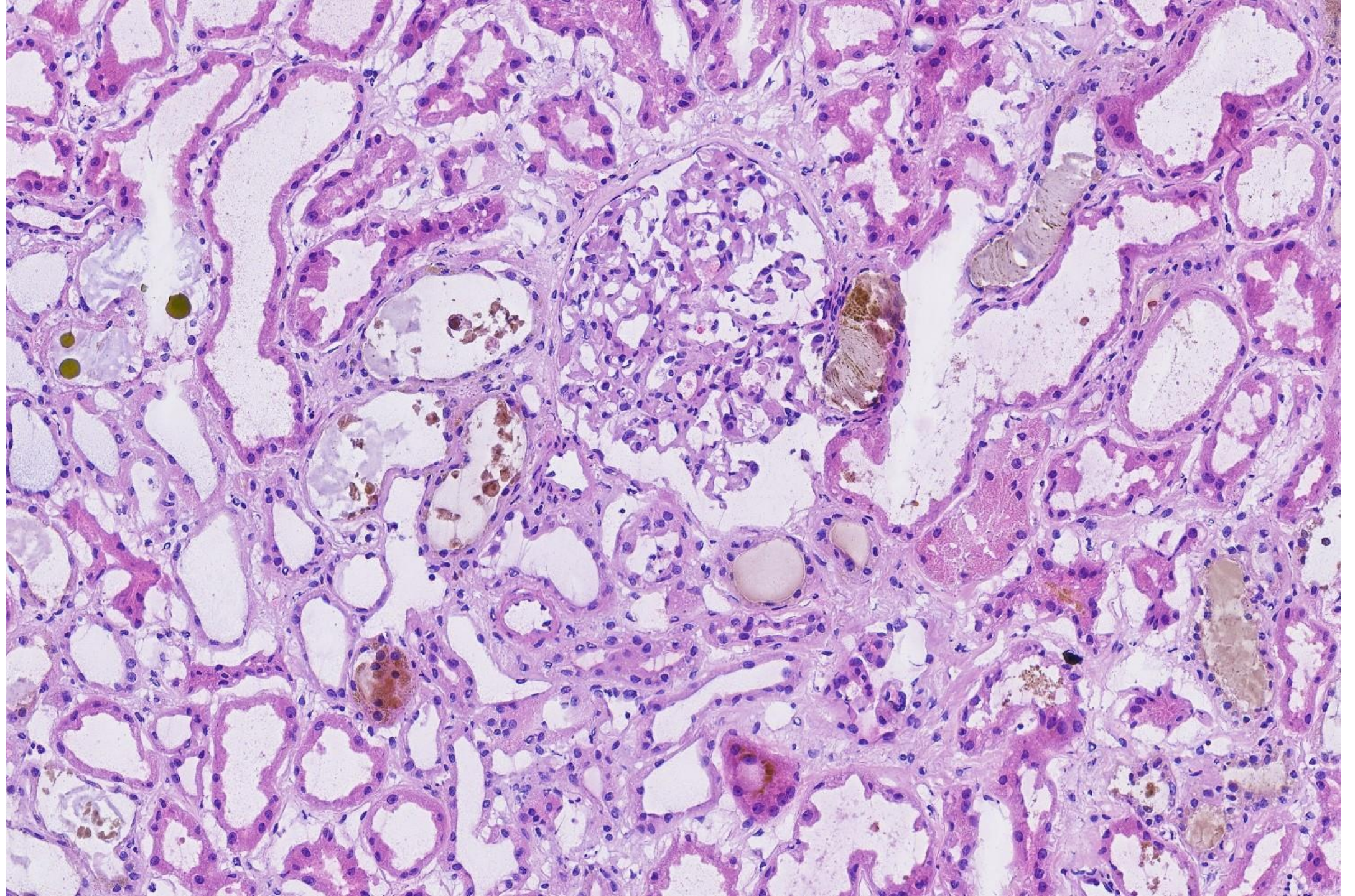

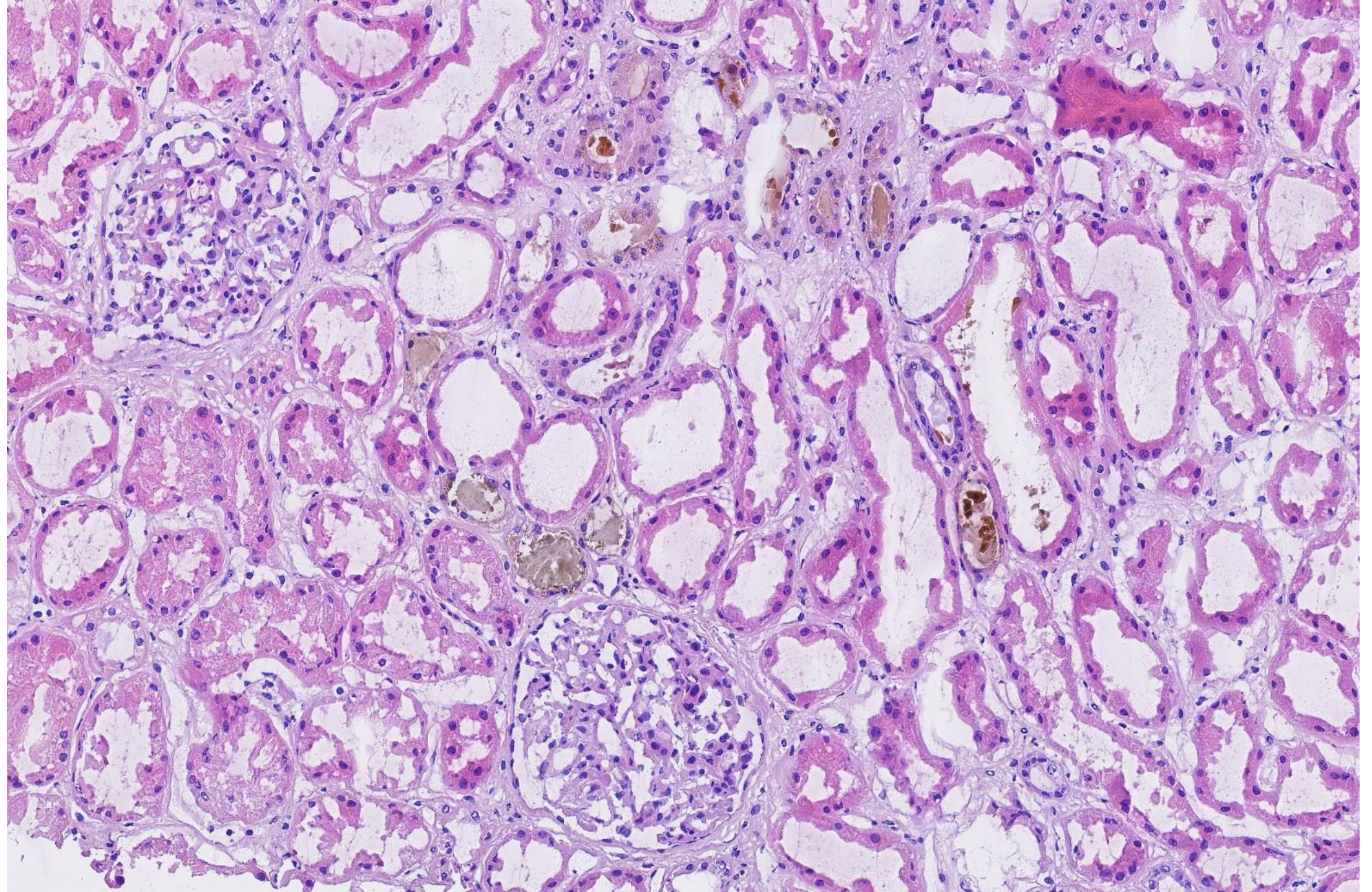

DIAGNOSIS?

26-1008

Jingjing Cao, Stephanie Siegmund; UCSF

14 yo male with 22 cm mediastinal mass

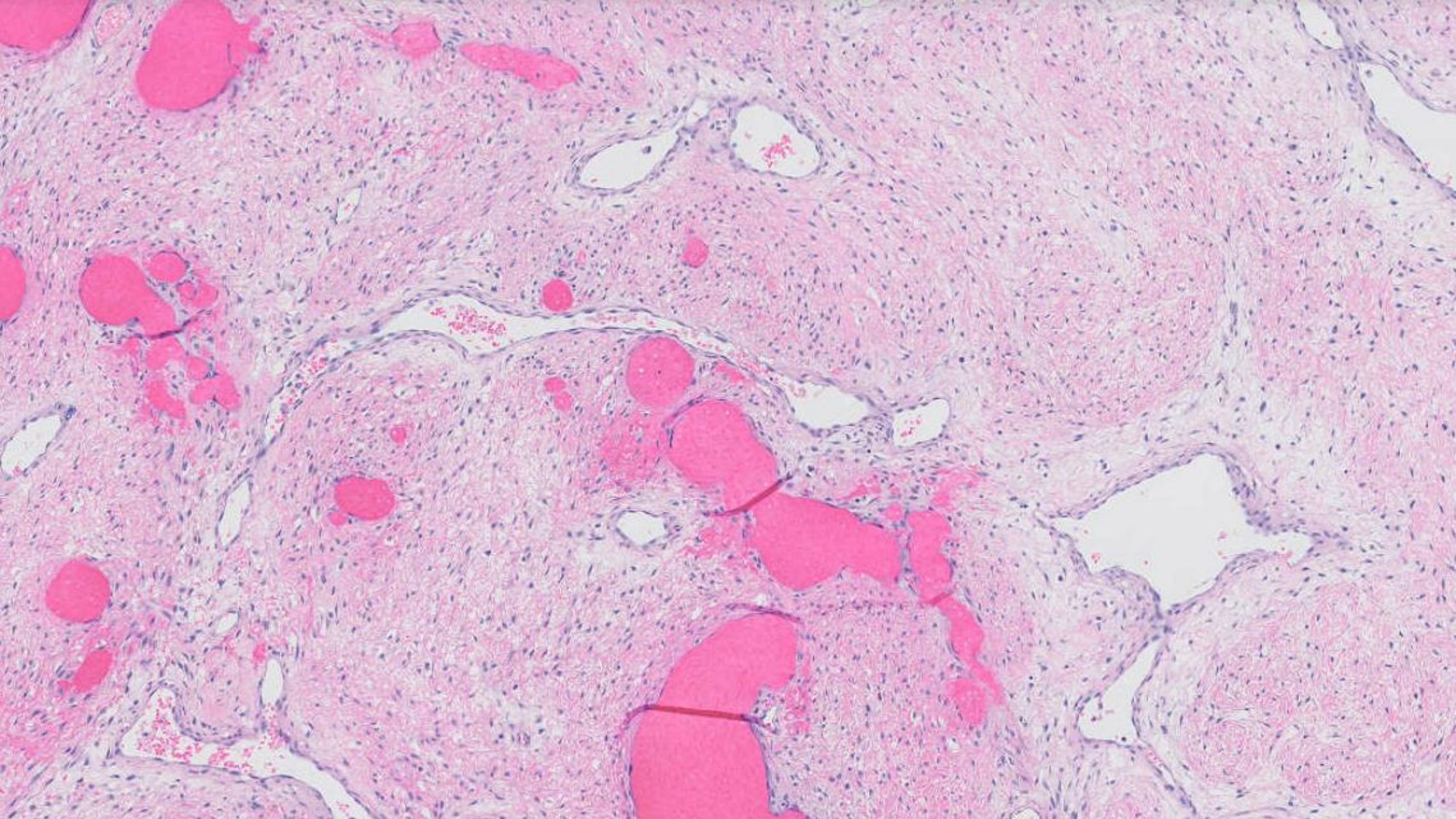

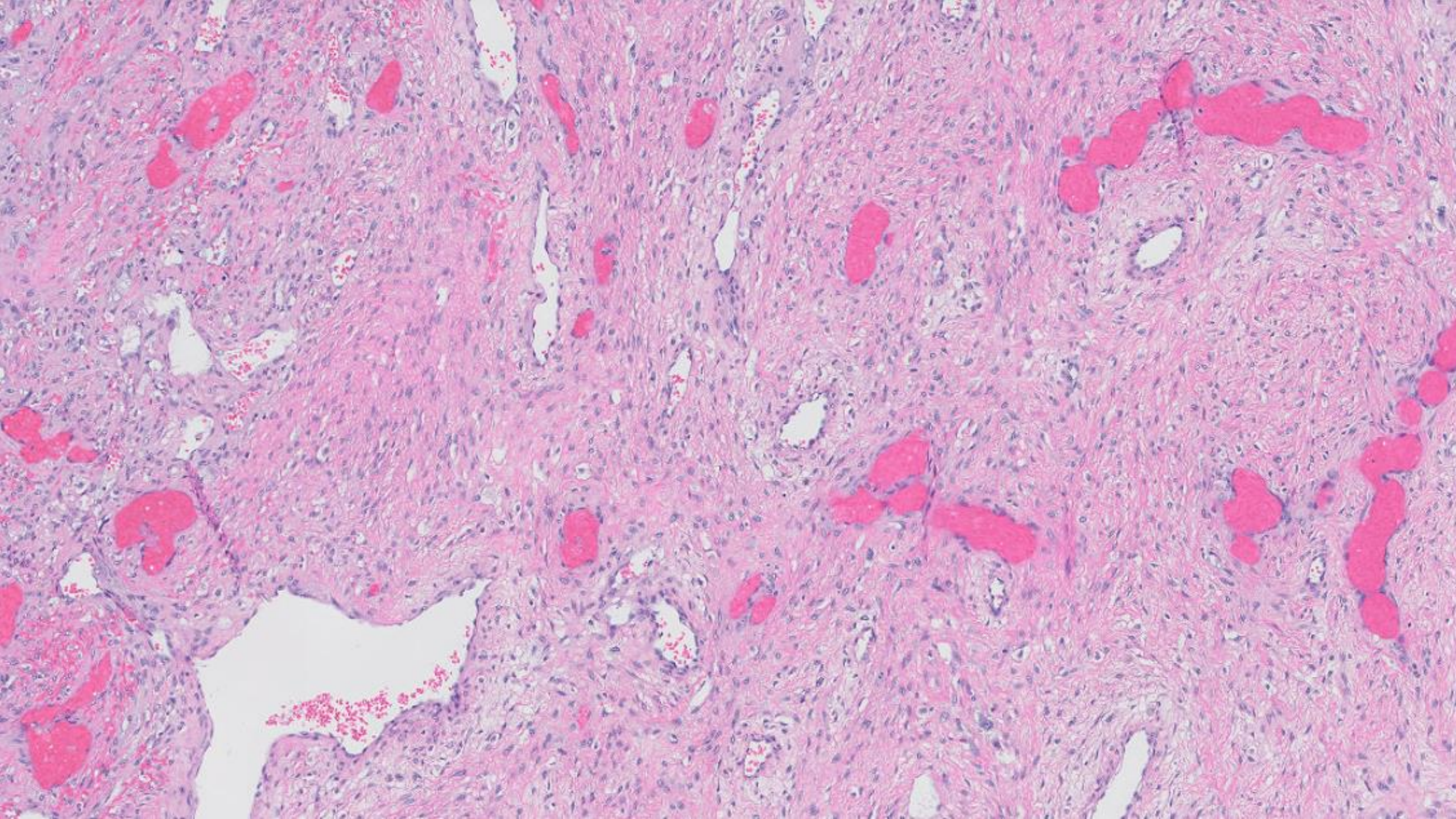

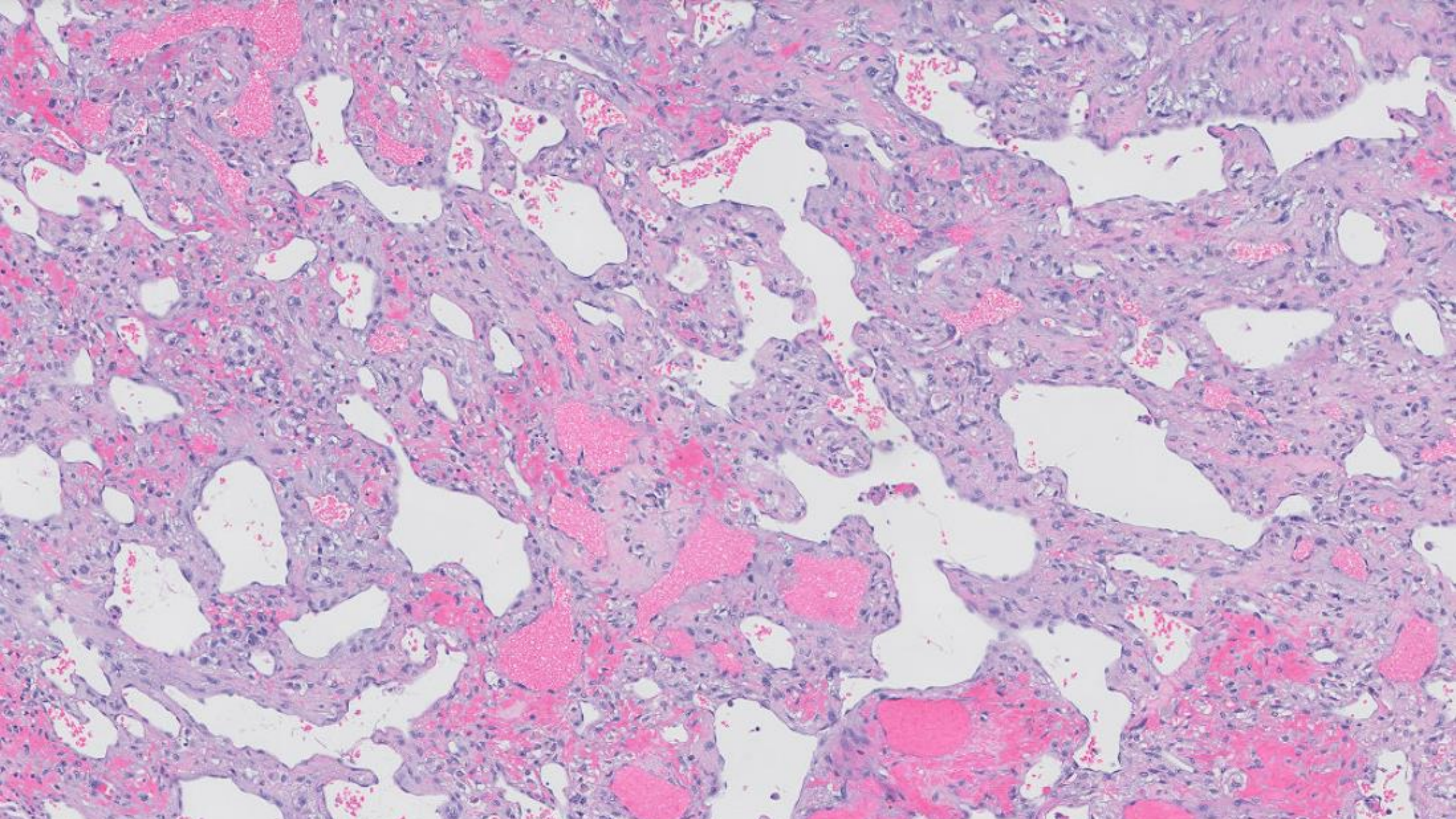

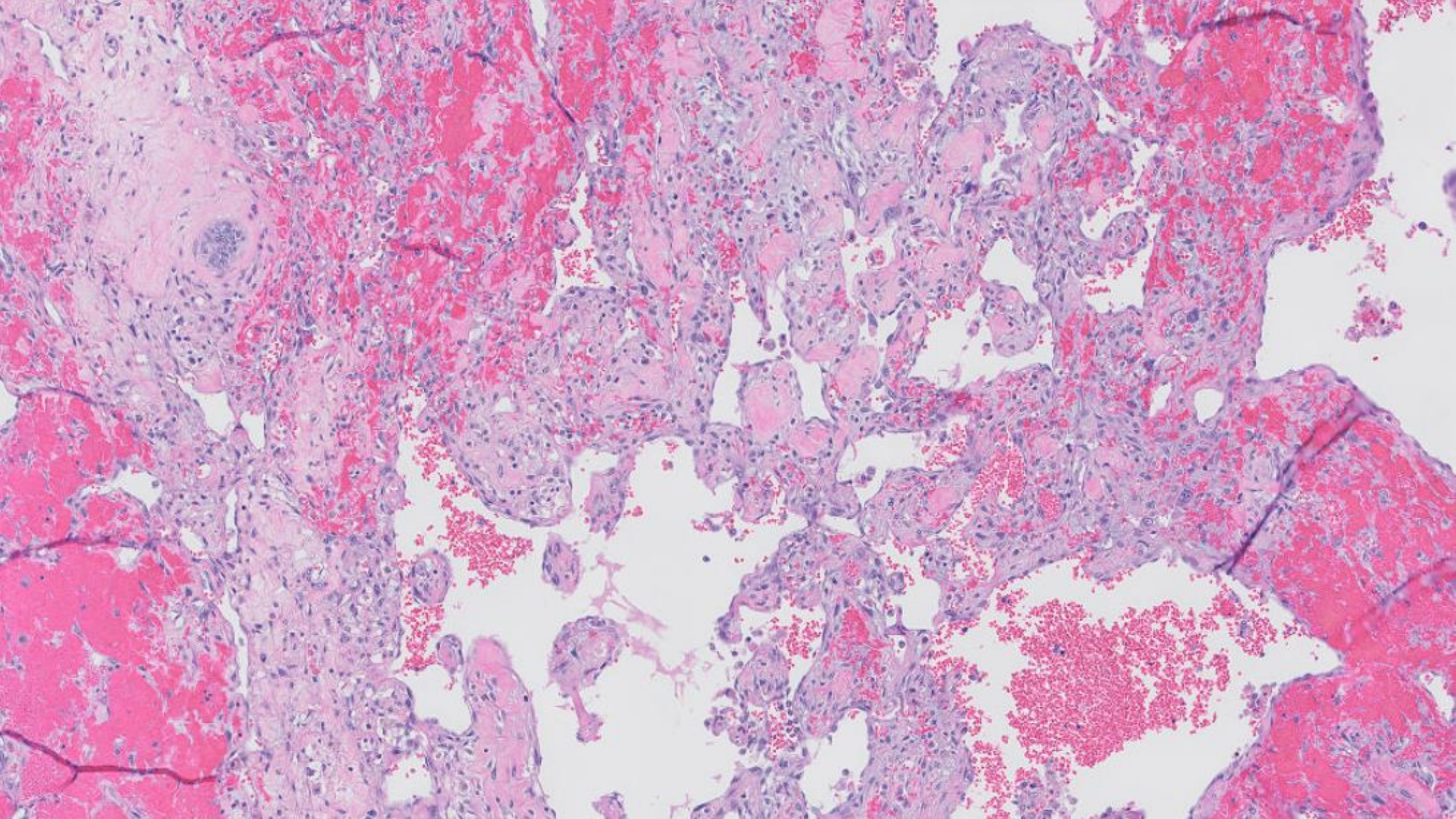

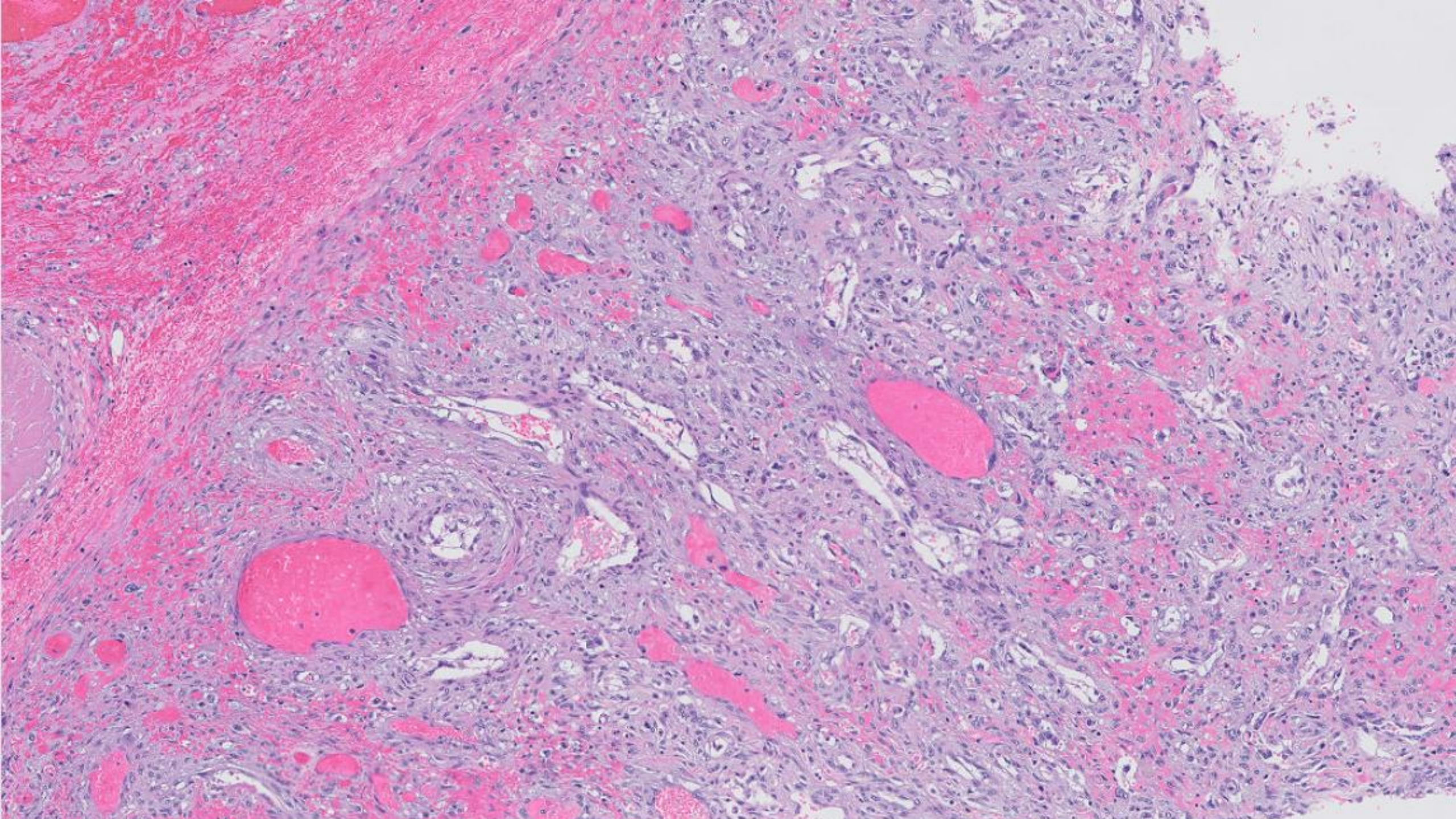

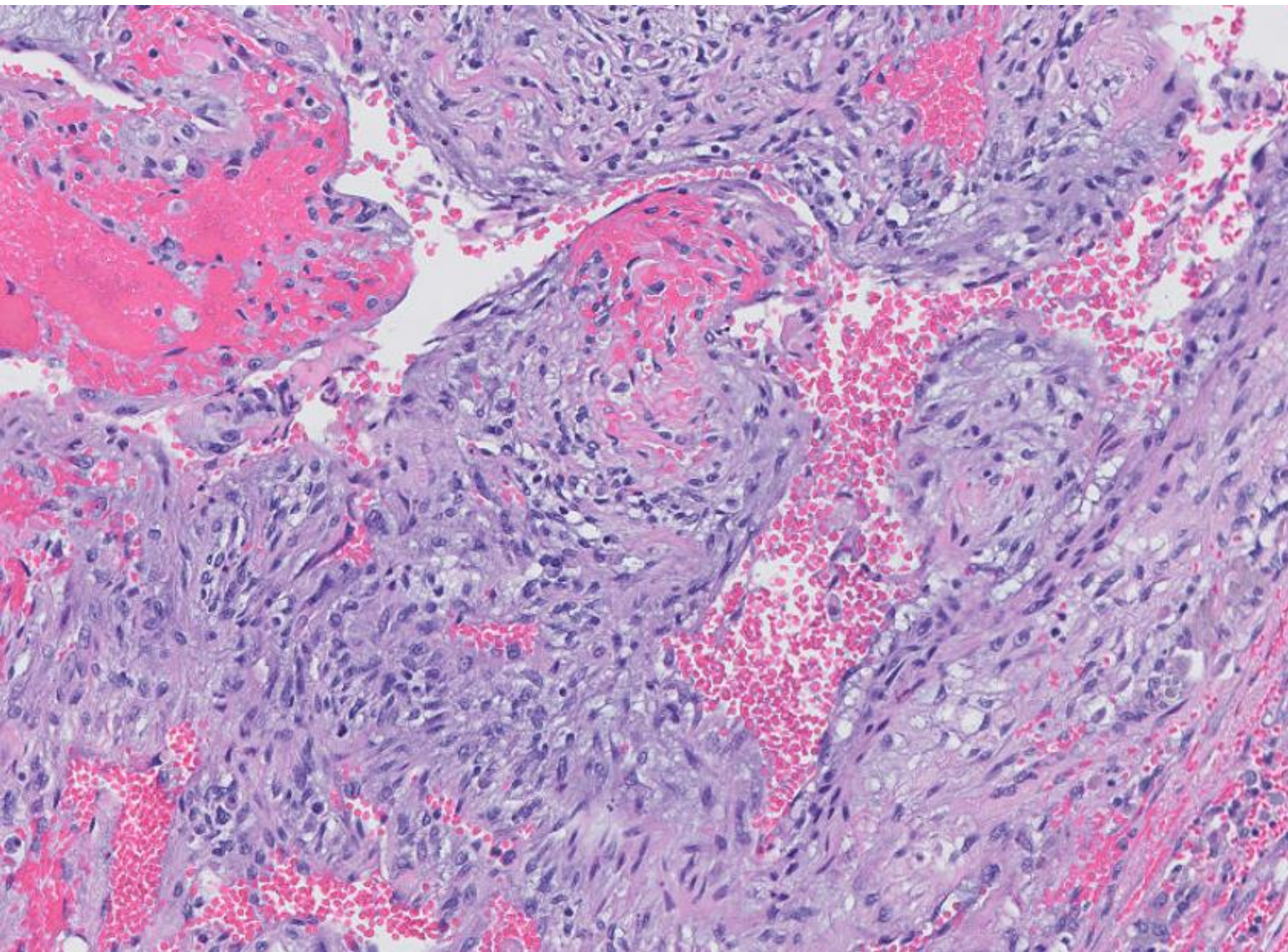

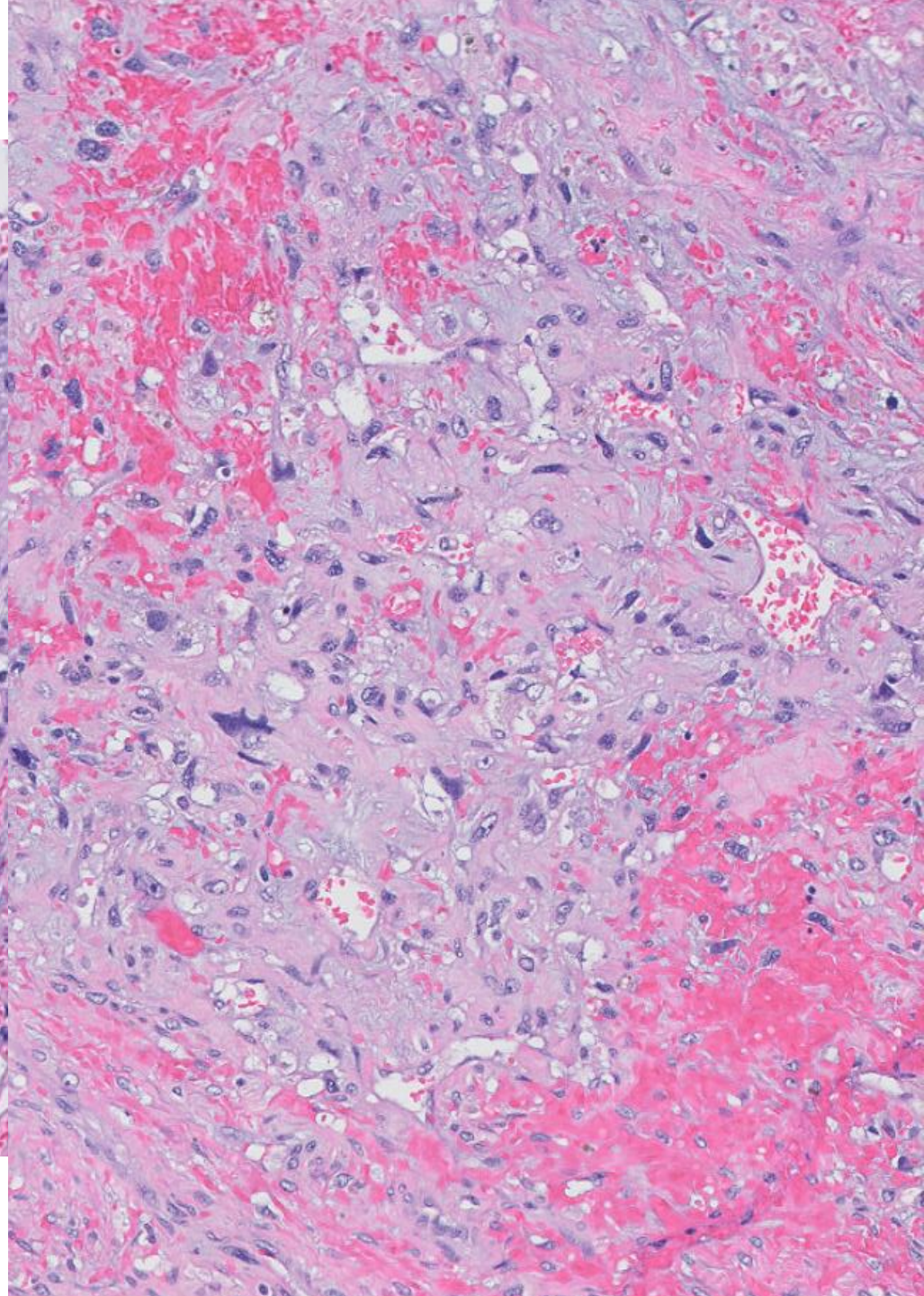

DIAGNOSIS?



