

Horvai2

A 16 year old girl with travel to Costa Rica several weeks ago sustained an insect bite on the right leg. This evolved into a presumed septic arthritis which was managed with antibiotics in Costa Rica. She returned to the US with persistent right leg pain and sustained a fracture of the left femur 3 days ago. Imaging revealed a pathologic fracture which was biopsied.



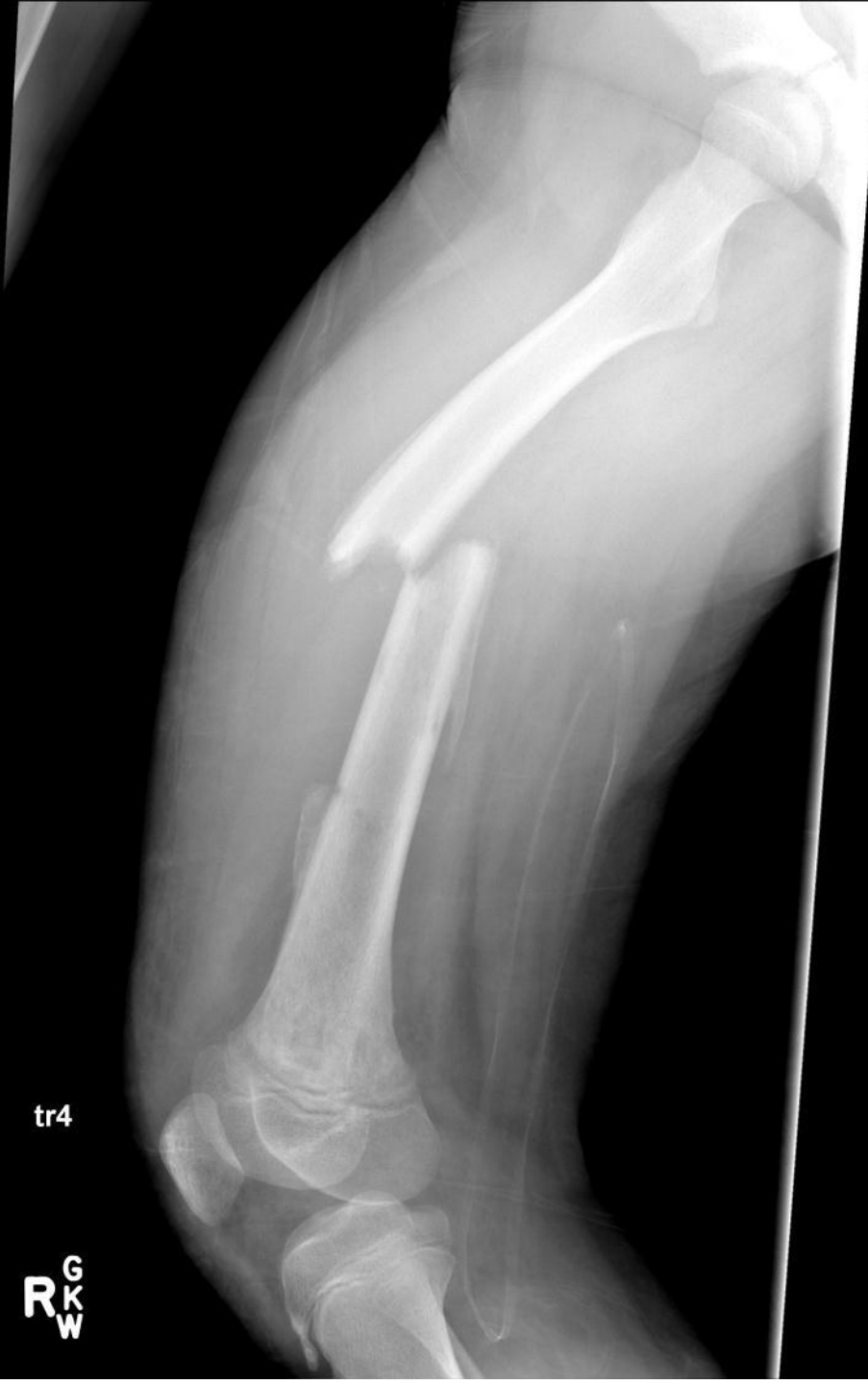

tr4

R^G
K
W







