

Horvai10

49 year old woman with a cartilage tumor involving the knee. The specimen is from the soft tissue.



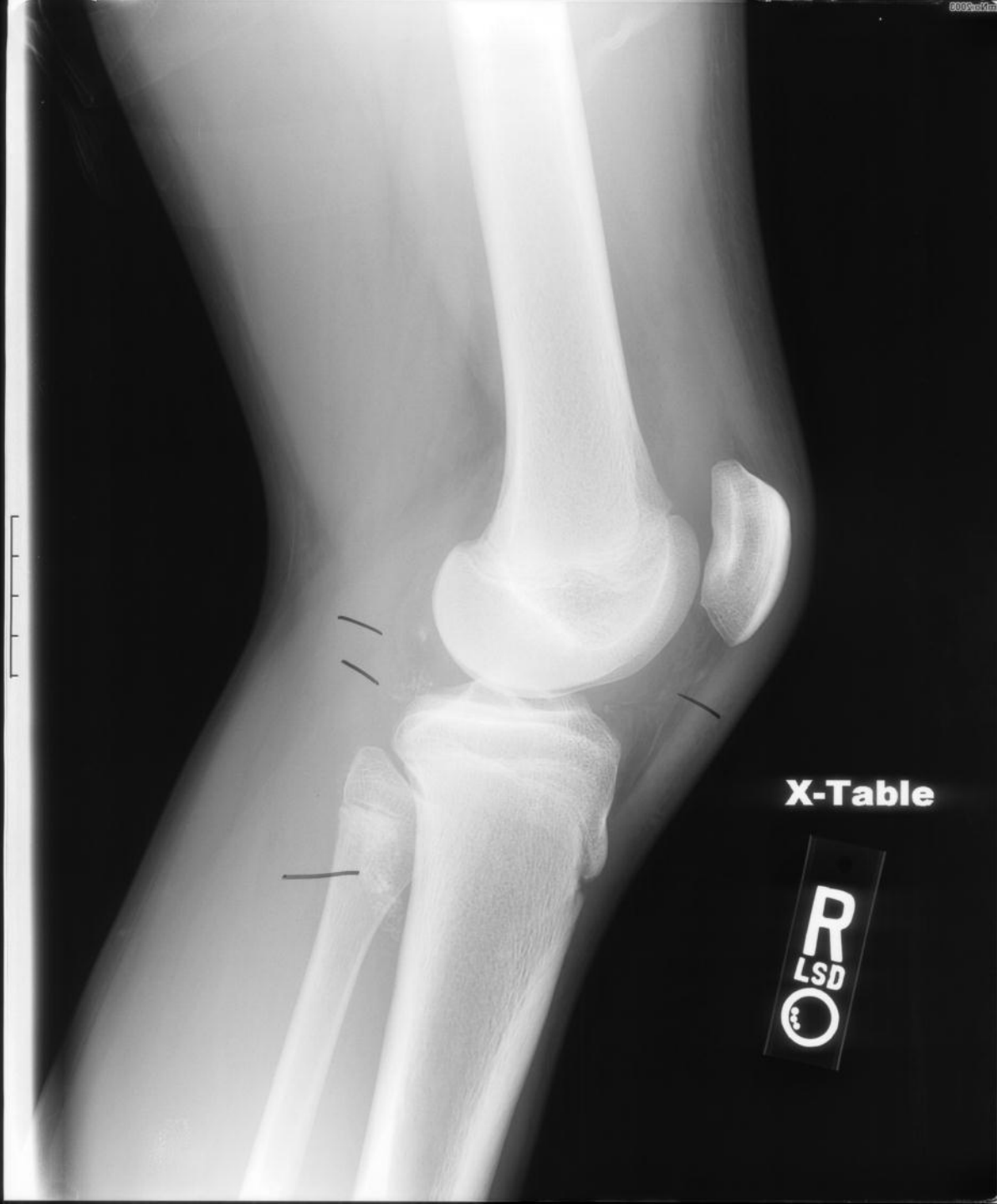

X-Table

R
LSD
O



